Srdce a krevní cévy

Heart and blood vessels

Rentgen srdce / X-ray of the heart

předožadní pohled / posteroanterior view



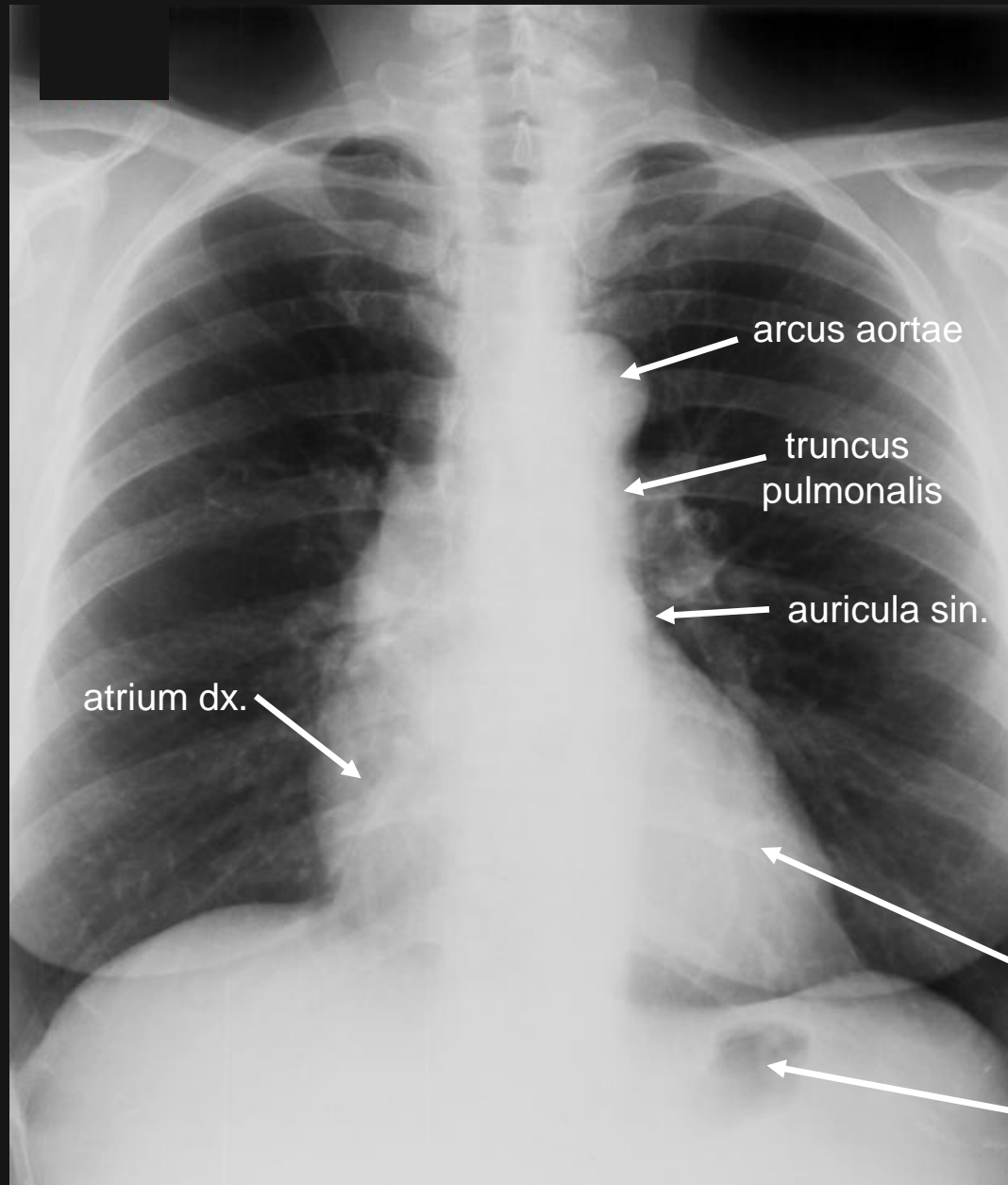

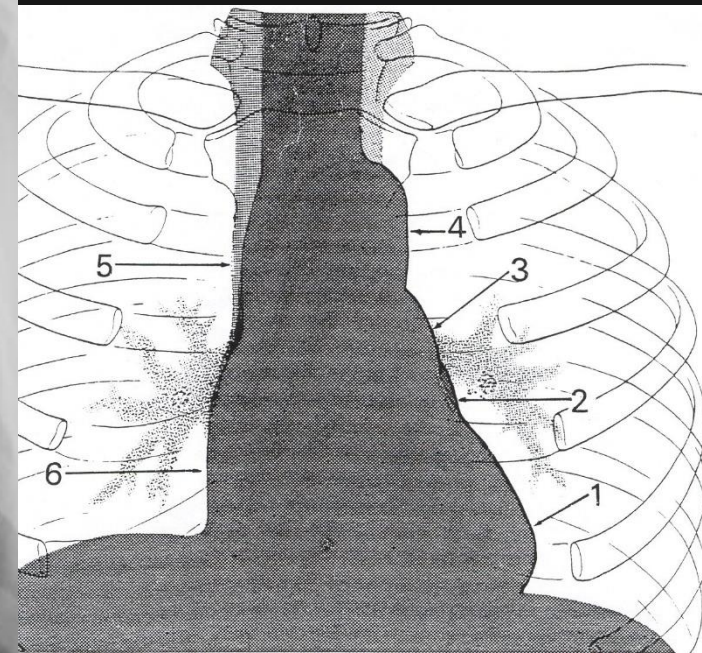

Rentgen srdce / X-ray of the heart – *posteroanterior view*



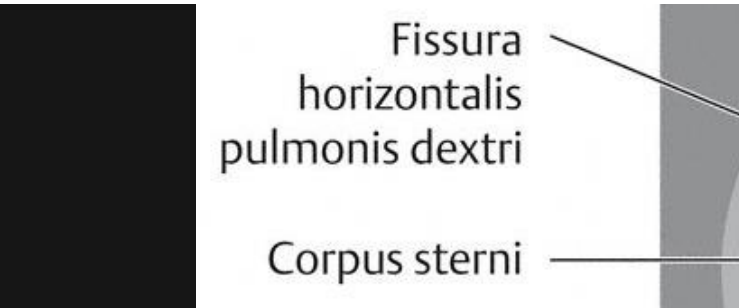

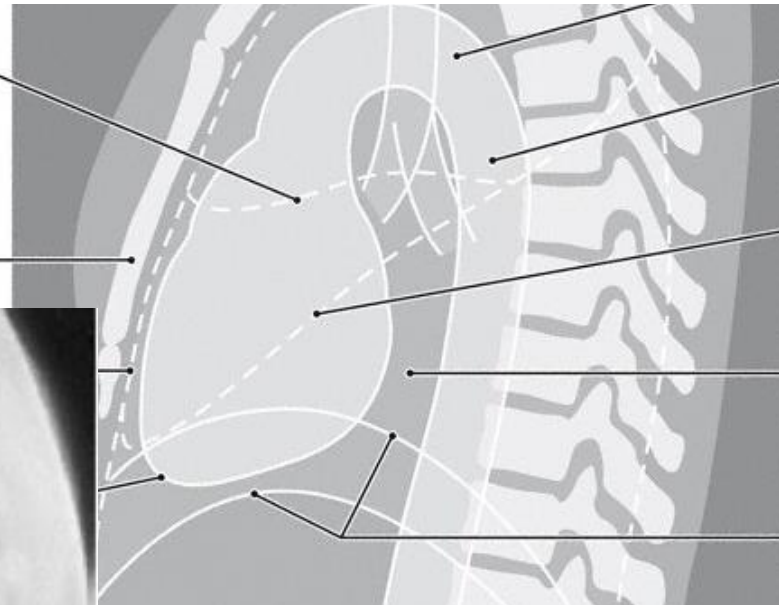

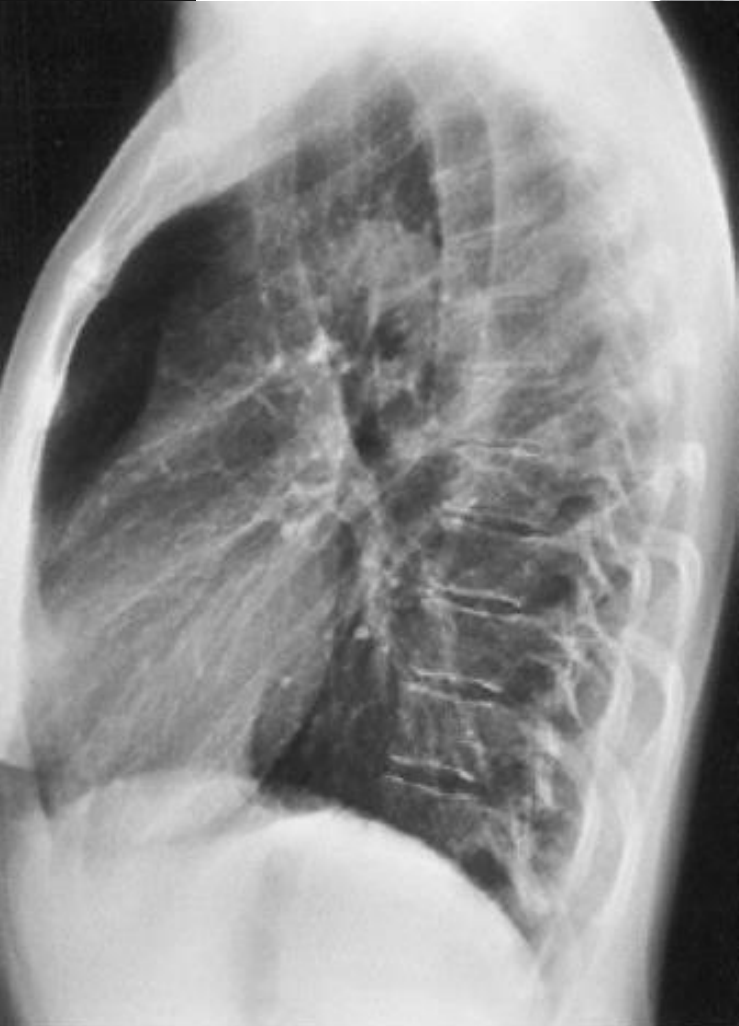

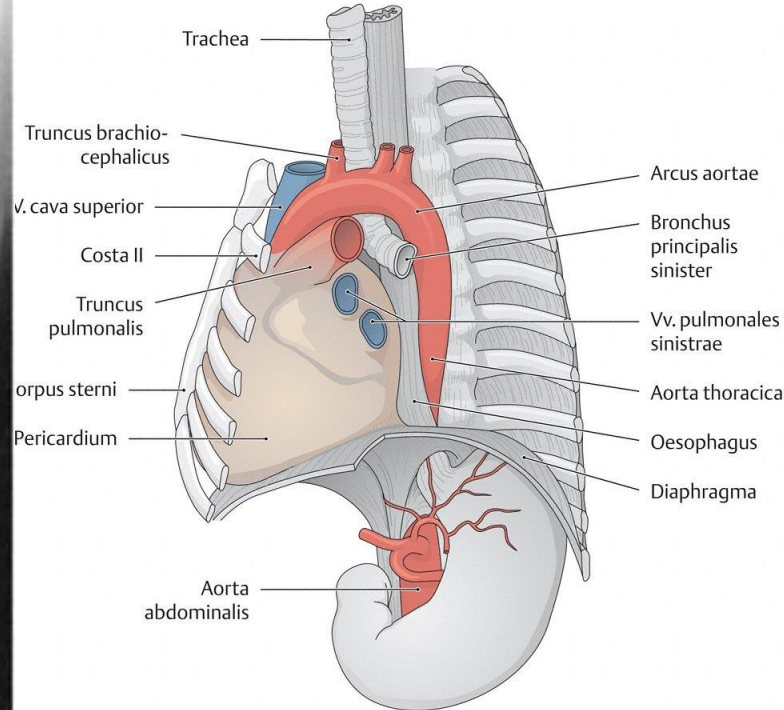

**Arteria coronaria dextra
Koronarografie /
Coronarography**



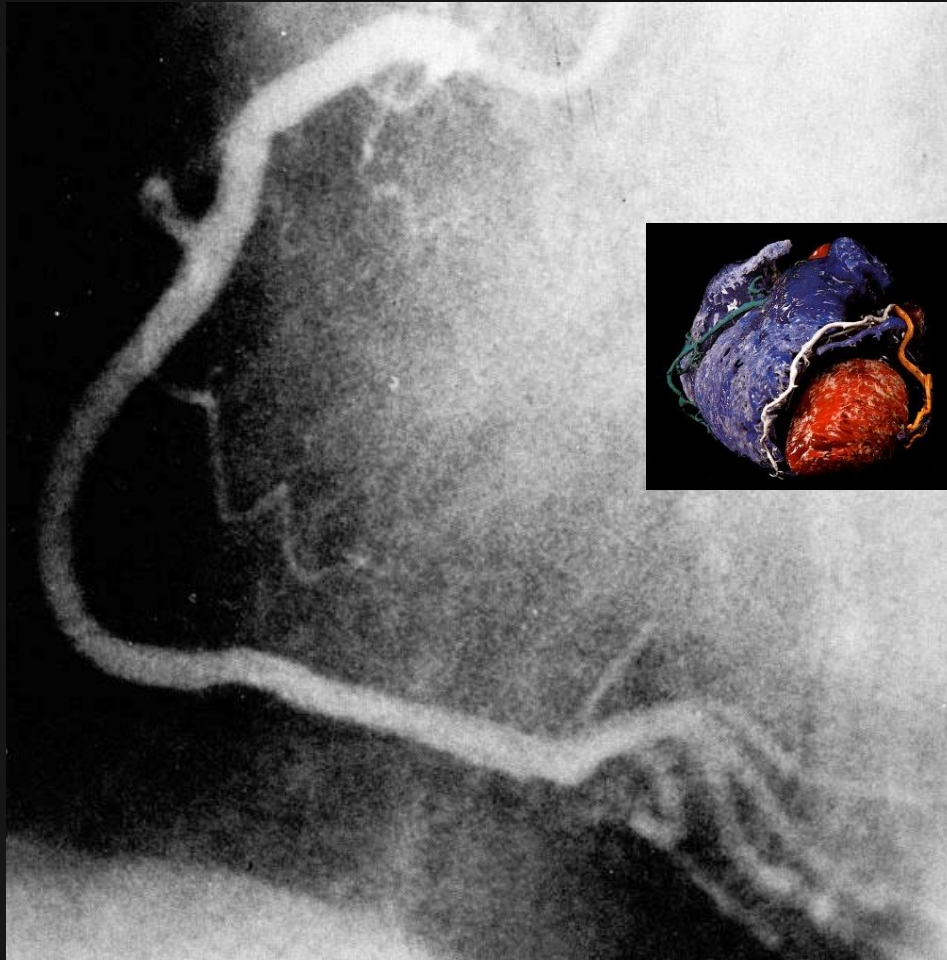

**Arteria coronaria sinistra
Koronarografie /
Coronarography**



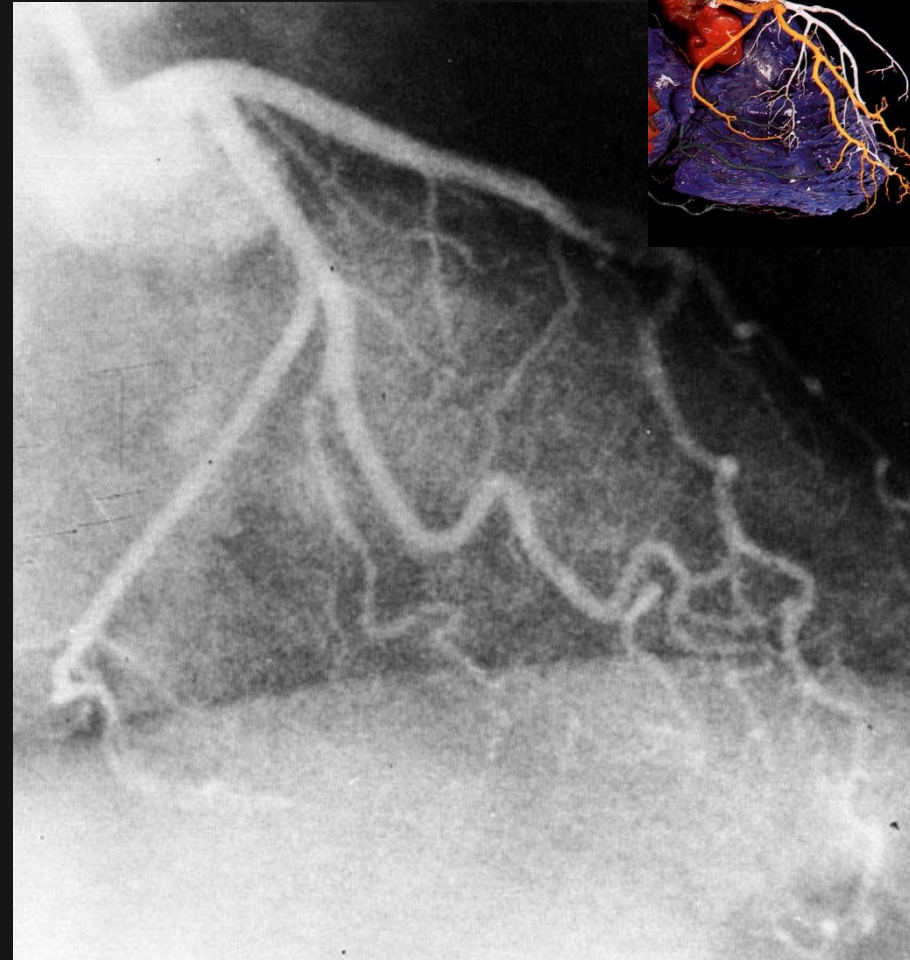

Perkutánní Transluminální Coronární Angioplastika (PTCA) Percutaneous Transluminal Coronary Angioplasty (PTCA)



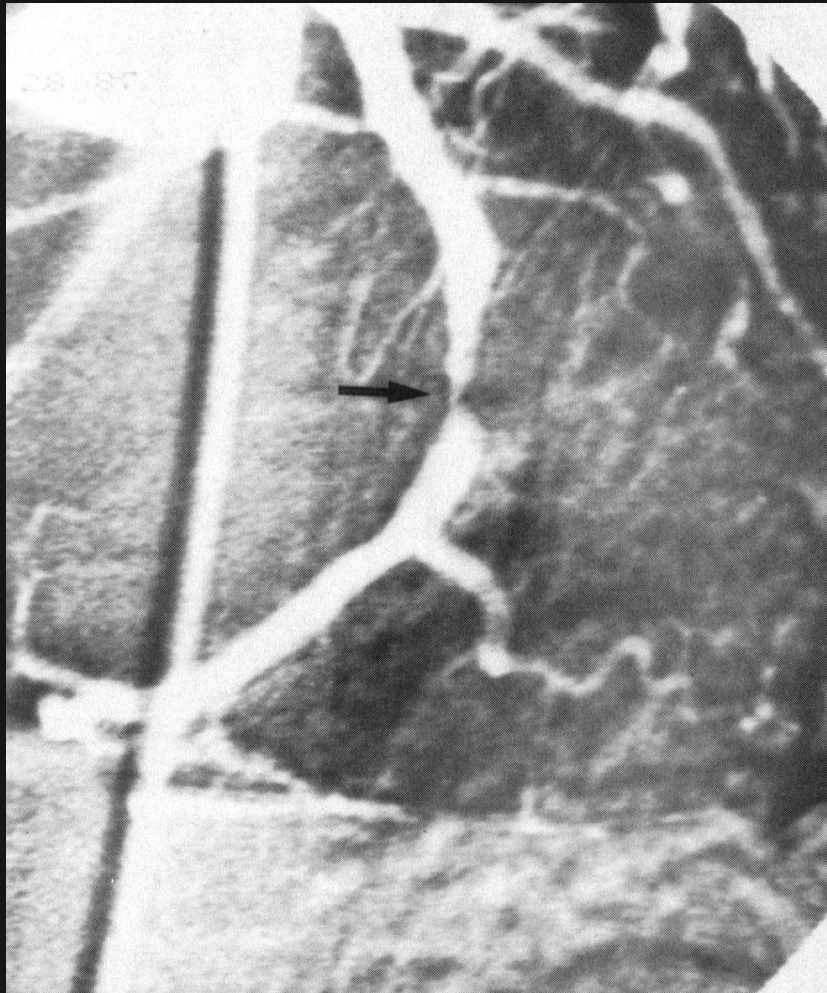

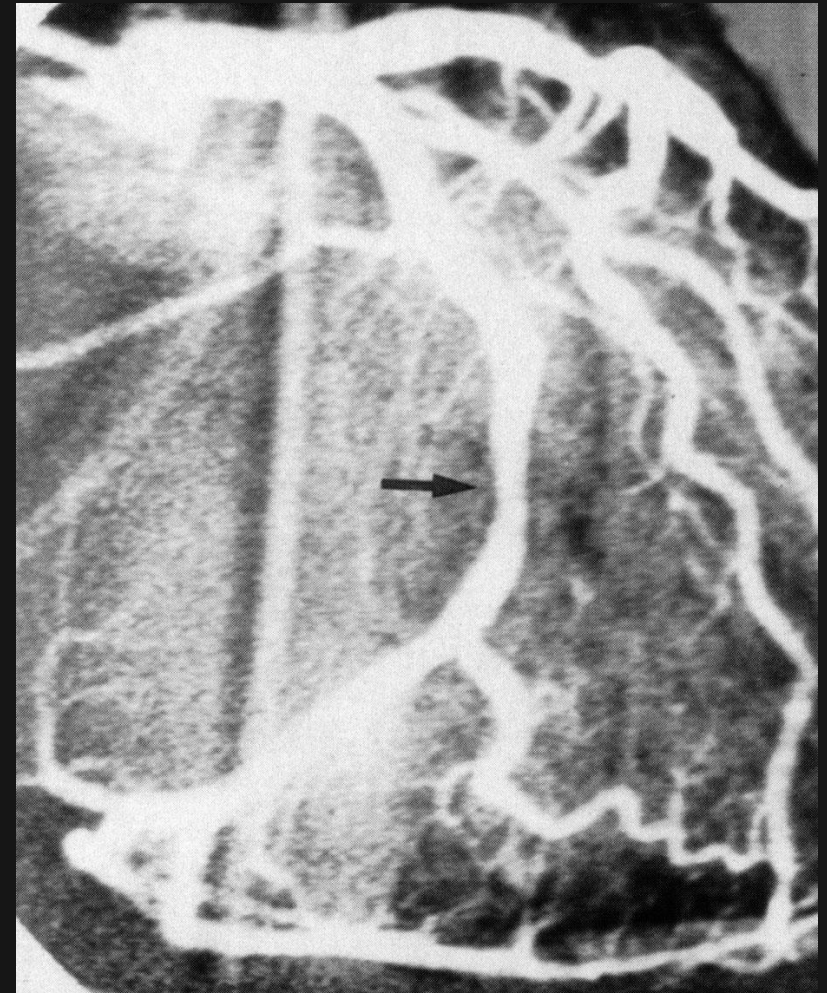

stenóza RIA / stenosis of anterior
interventricular ramus
angiografie s jódovou kontrastní látkou
angiography with iodine contrast fluid



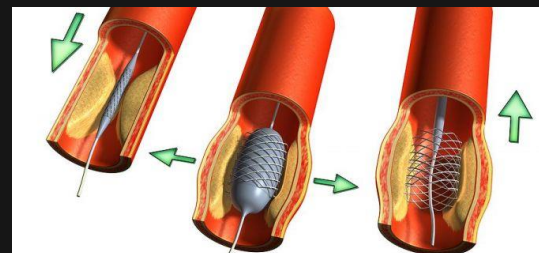

dilatace stenózy
metodou PTCA
dilation of stenosis
with PTCA

3D CT koronarografie / 3D CT coronarography

pohled zepředu / anterior view



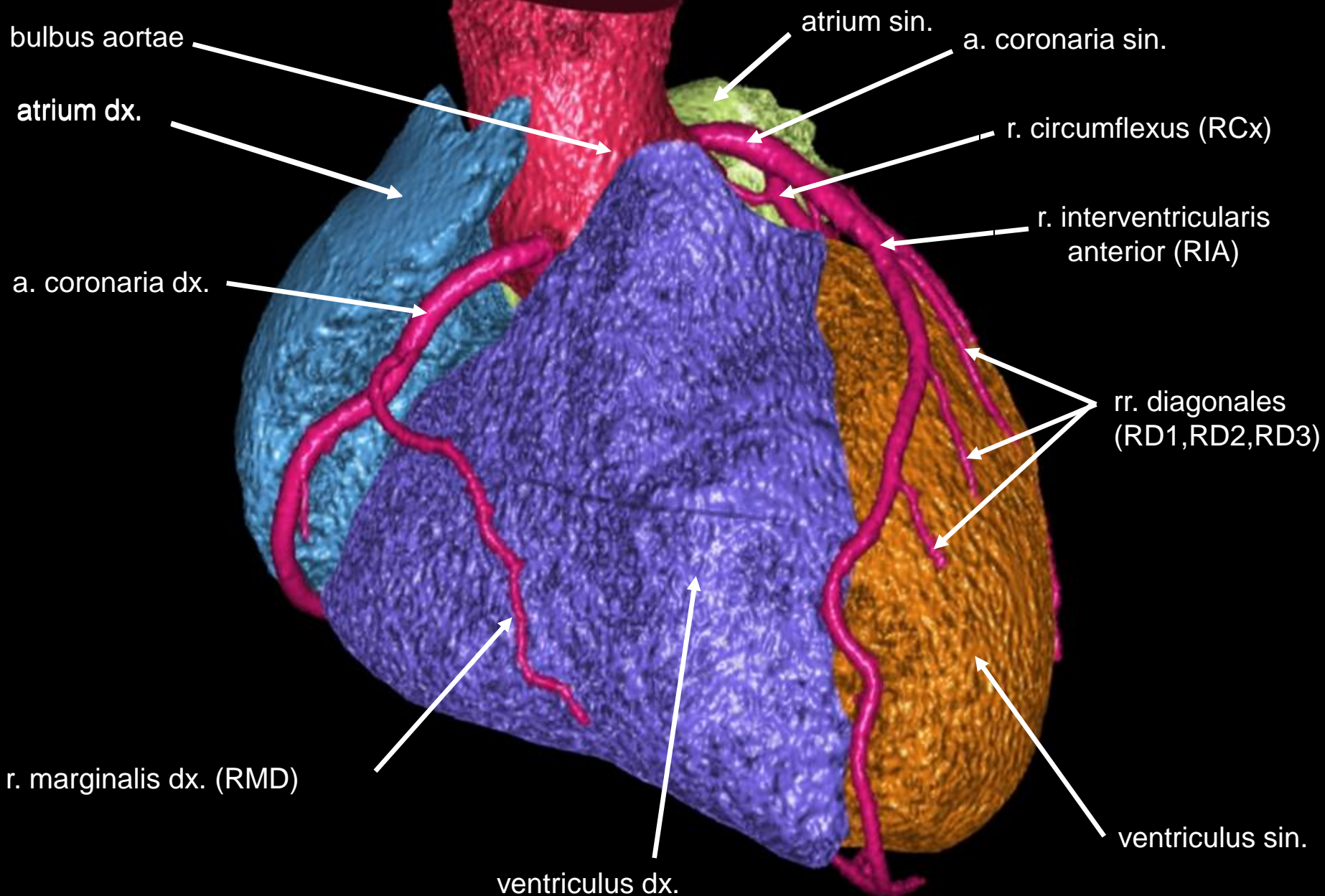

3D CT koronarografie / 3D CT coronarography *pohled zdola / inferior view*

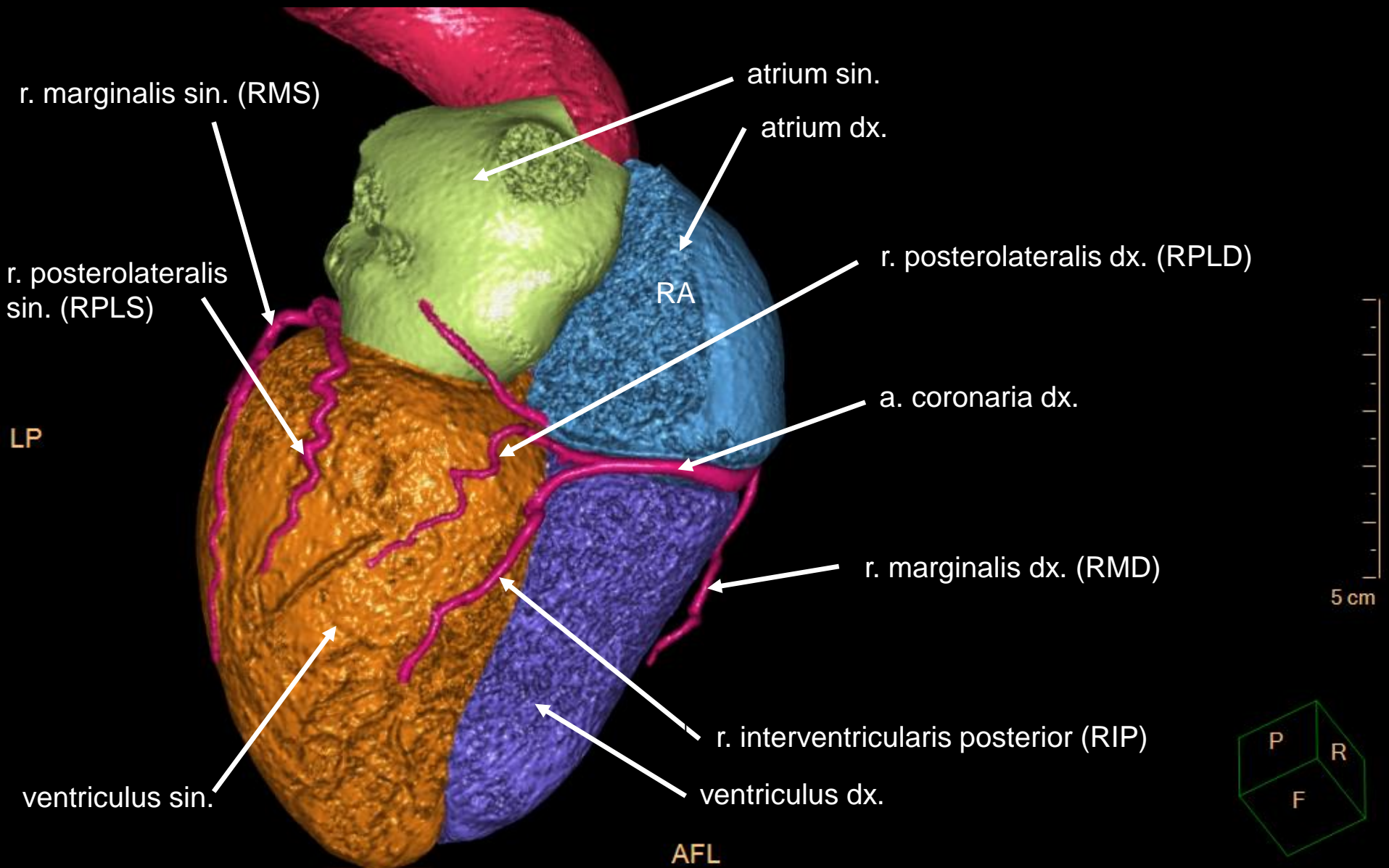

3D CT koronarografie / 3D CT coronarography – je to nutné ještě jednou ???



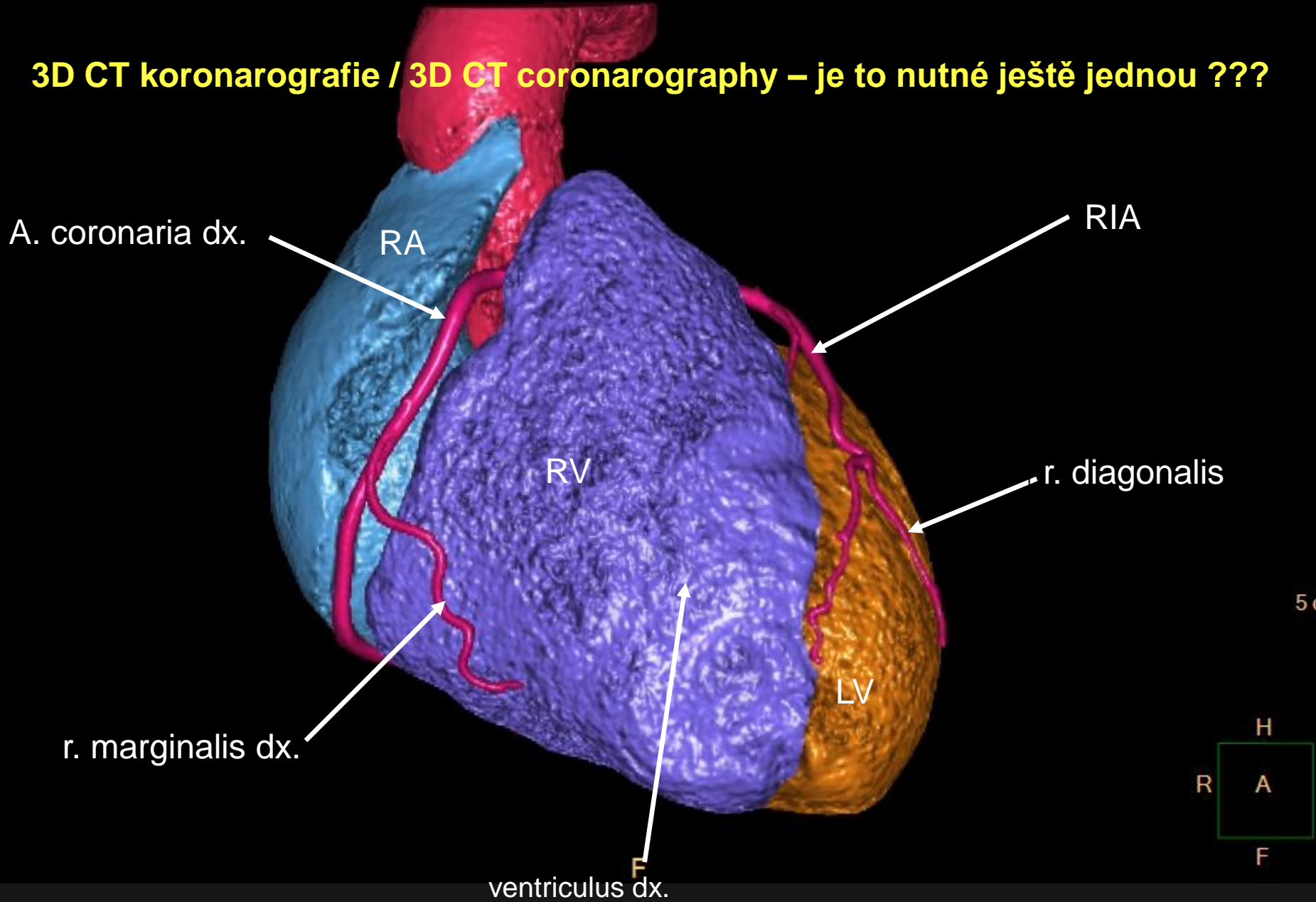

3D CT koronarografie / 3D CT coronarography

pohled zleva / left view



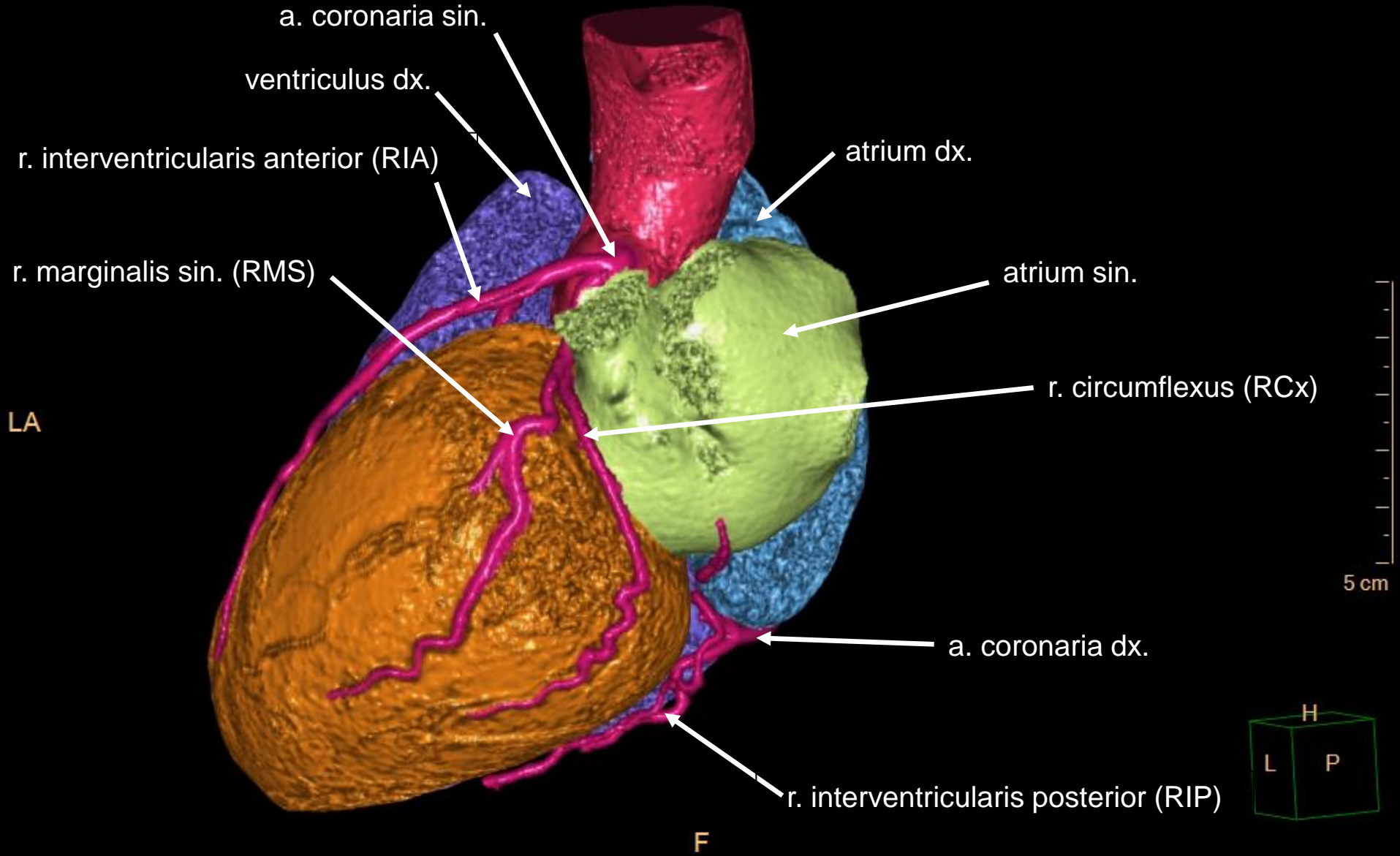

3D CT koronarografie / 3D CT coronarography

pohled zprava / right view



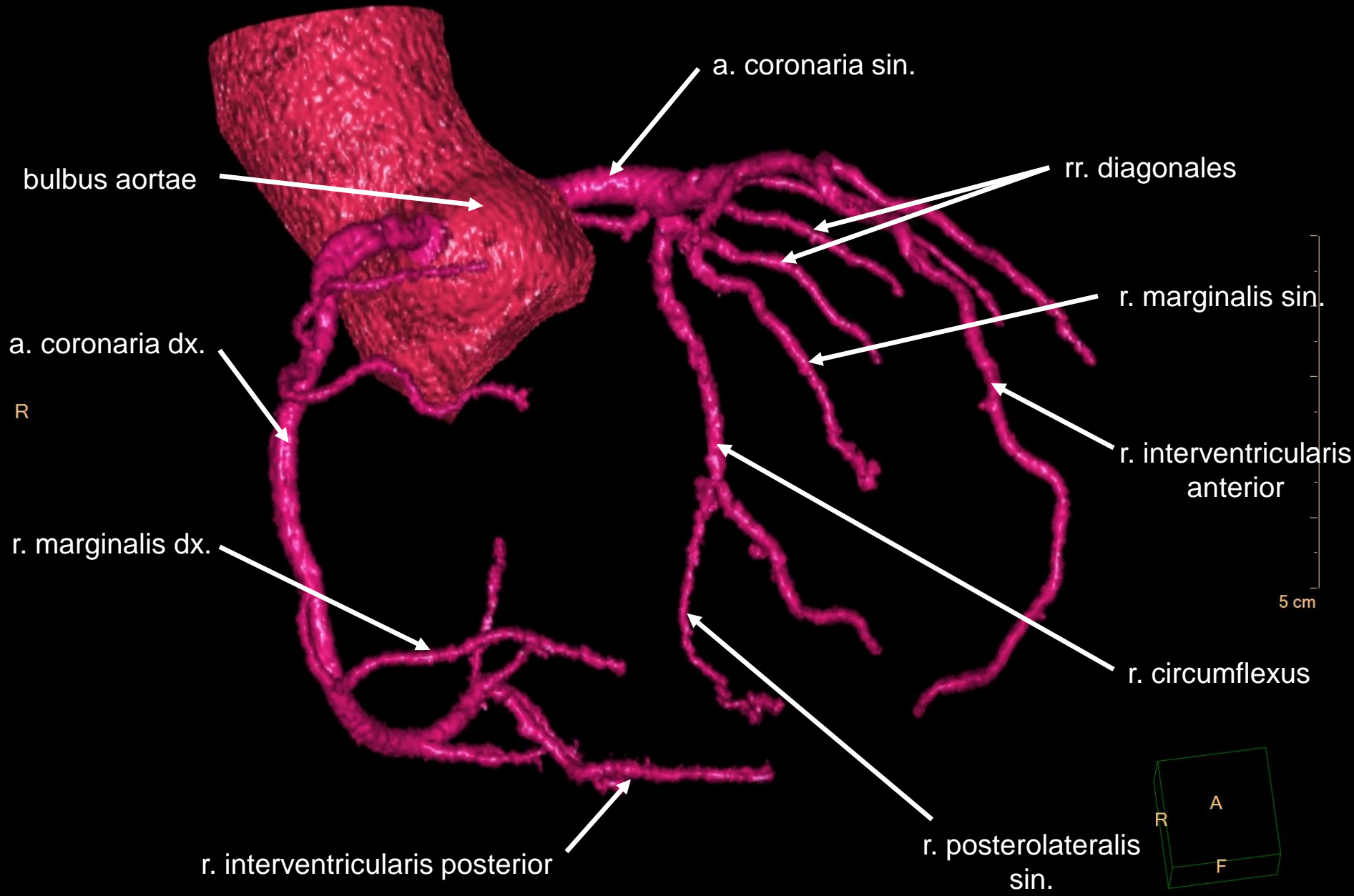

3D CT koronarografie / 3D CT coronarography

pohled zleva / left view



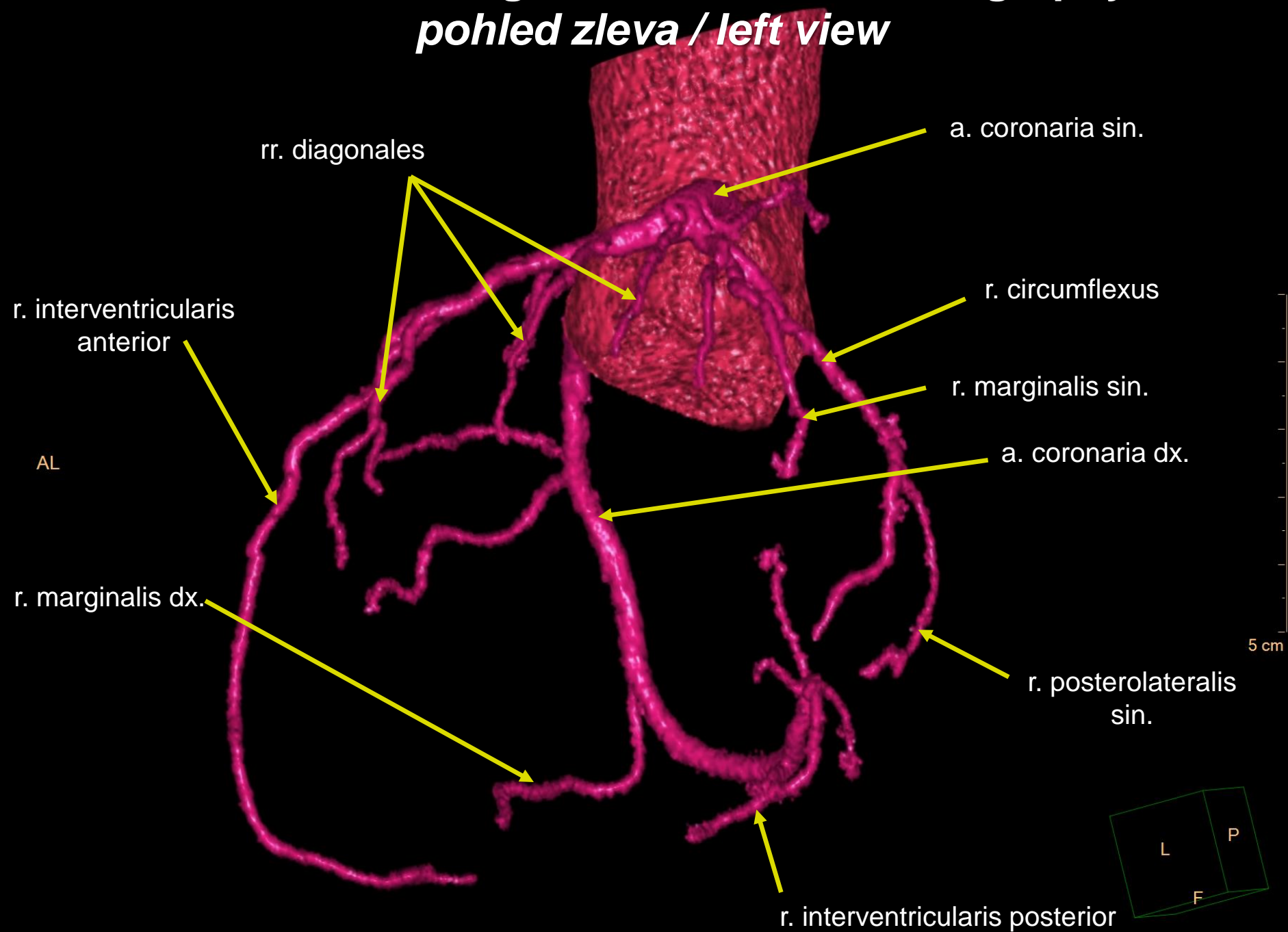

3D CT koronarografie / 3D CT coronarography

Bypass z a. thoracica interna sinistra na RIA („LIMA-RIA“) (1)

Bypass using a. thoracica interna sinistra to RIA („LIMA-RIA“) (1)

Aortokoronární bypass pomocí štěpu z v. saphena magna na RCx (2) a ACR (3)

Aortocoronary bypass using v. saphena magna graft to RCx (2) and ACR (3)

pohled zepředu / anterior view



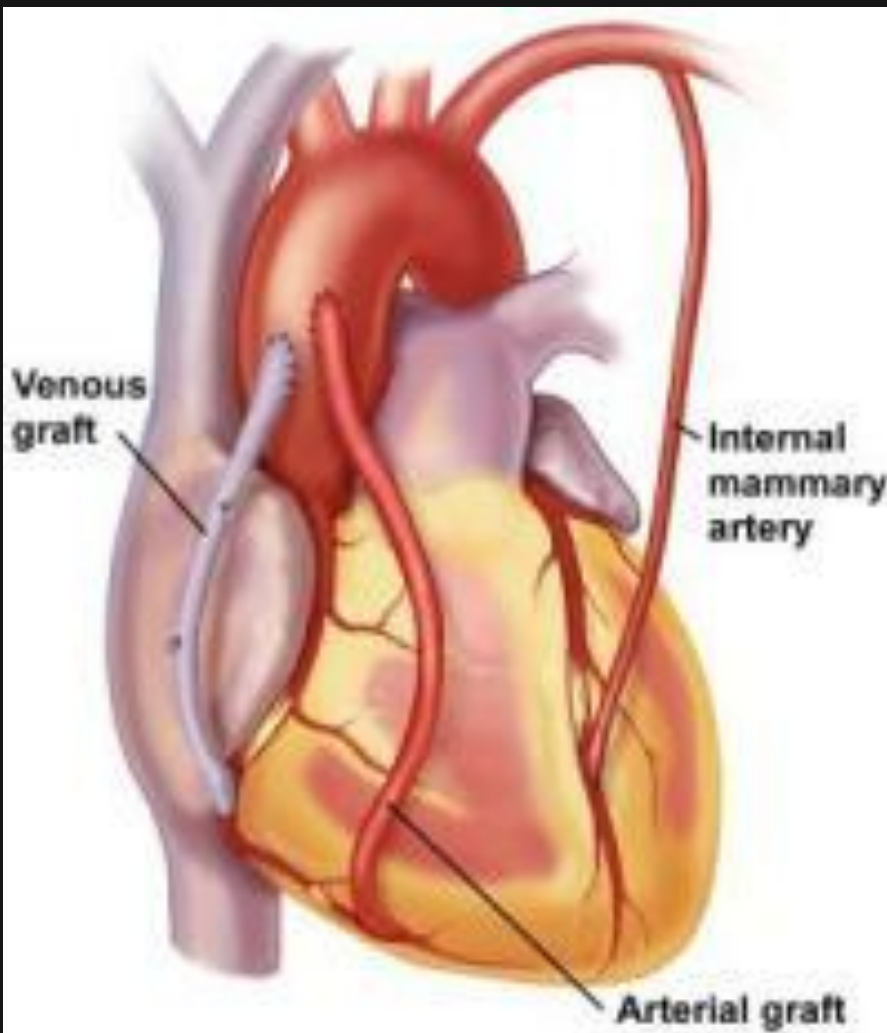

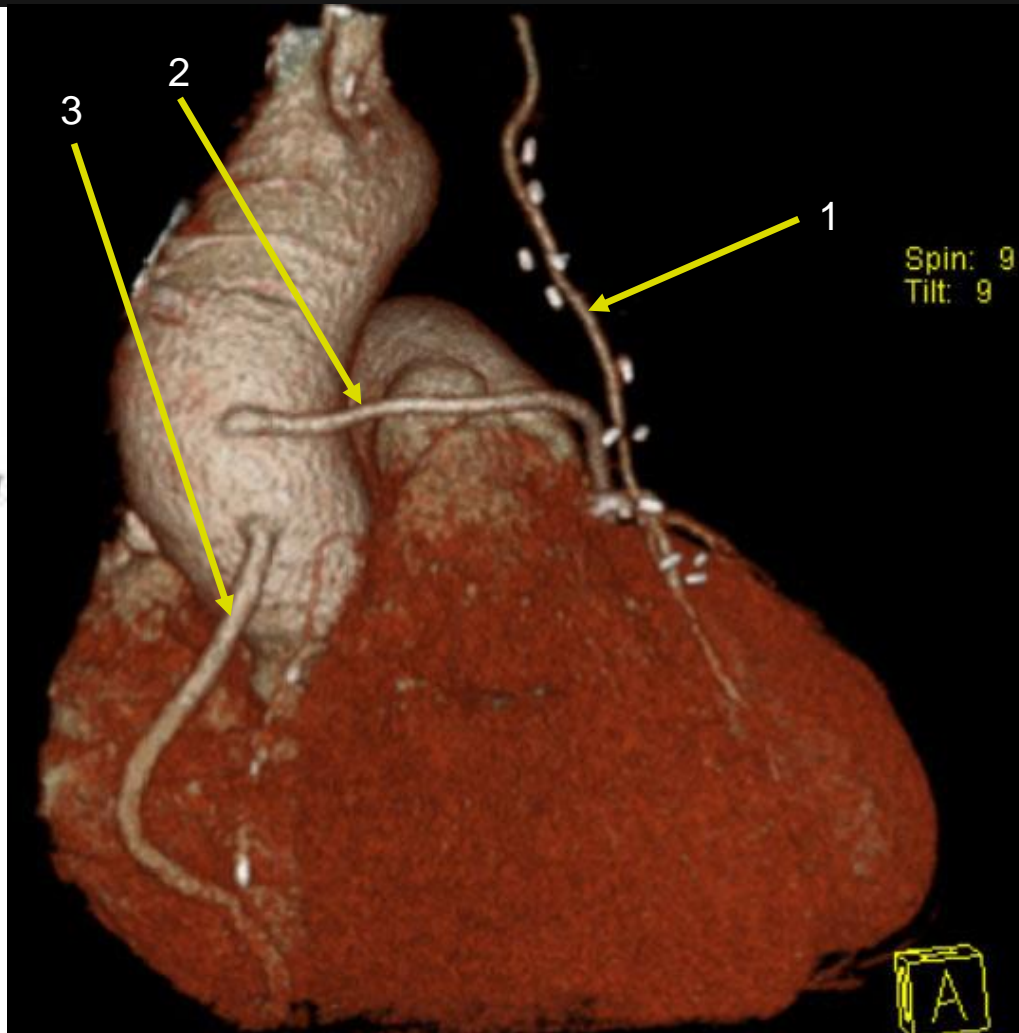

MR srdce / MRI of the heart

transverzální řez / transverse section



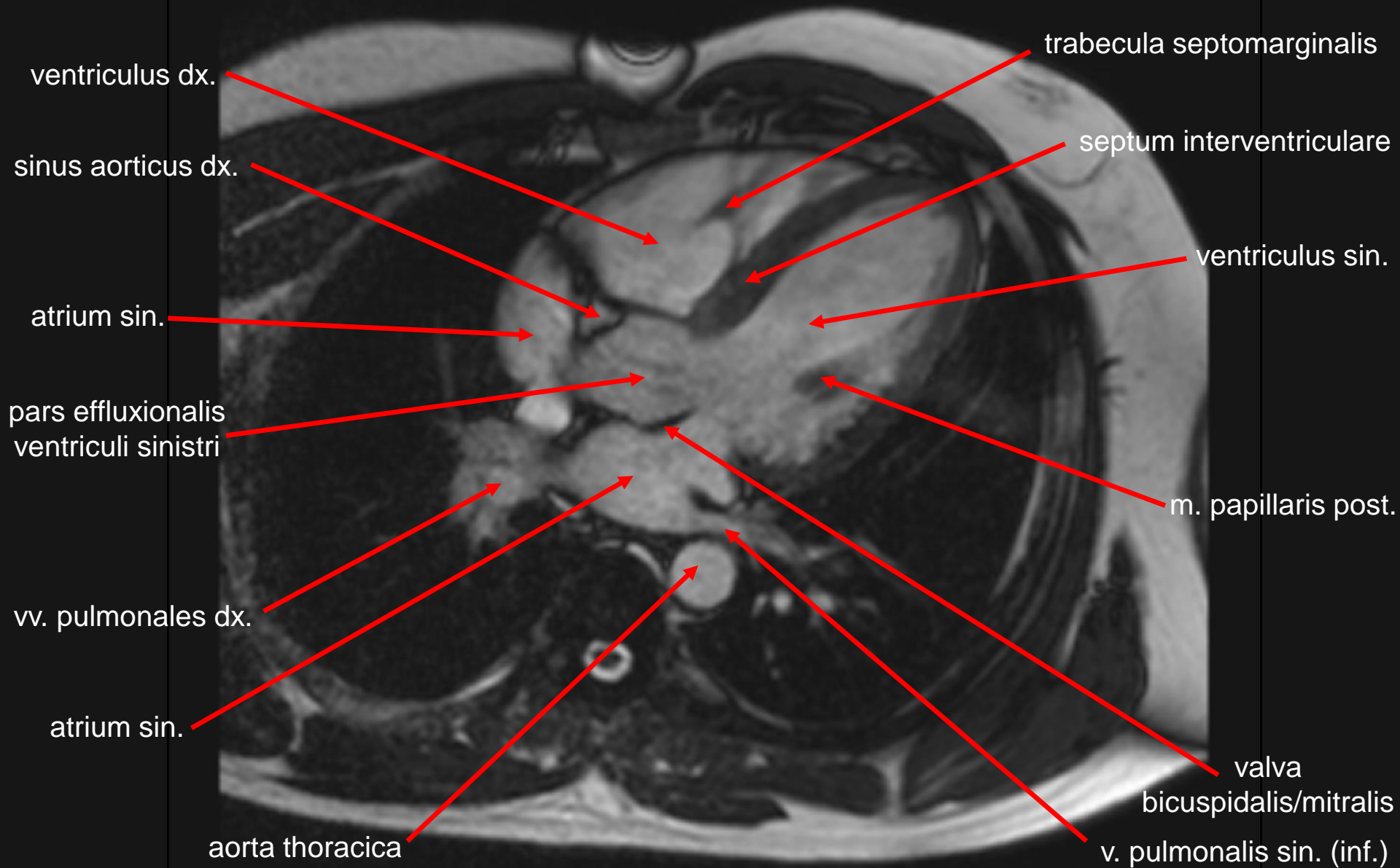

MR srdce / MRI of the heart

transverzální řez / transverse section



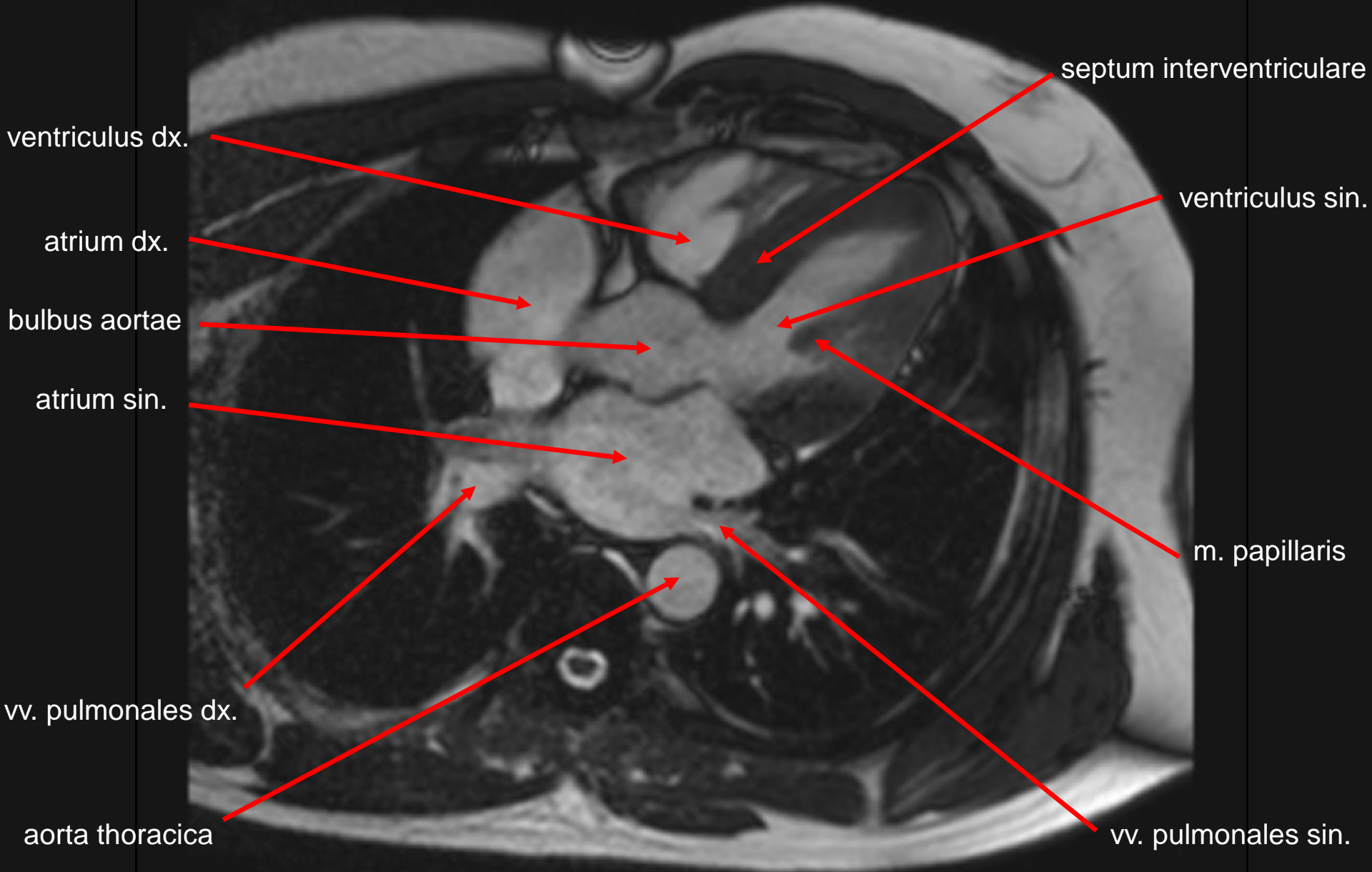

MR srdce: výtoková část levé komory

MRI of the heart: pars/tractus effluxionalis ventriculi sinistri (aortic outflow tract)



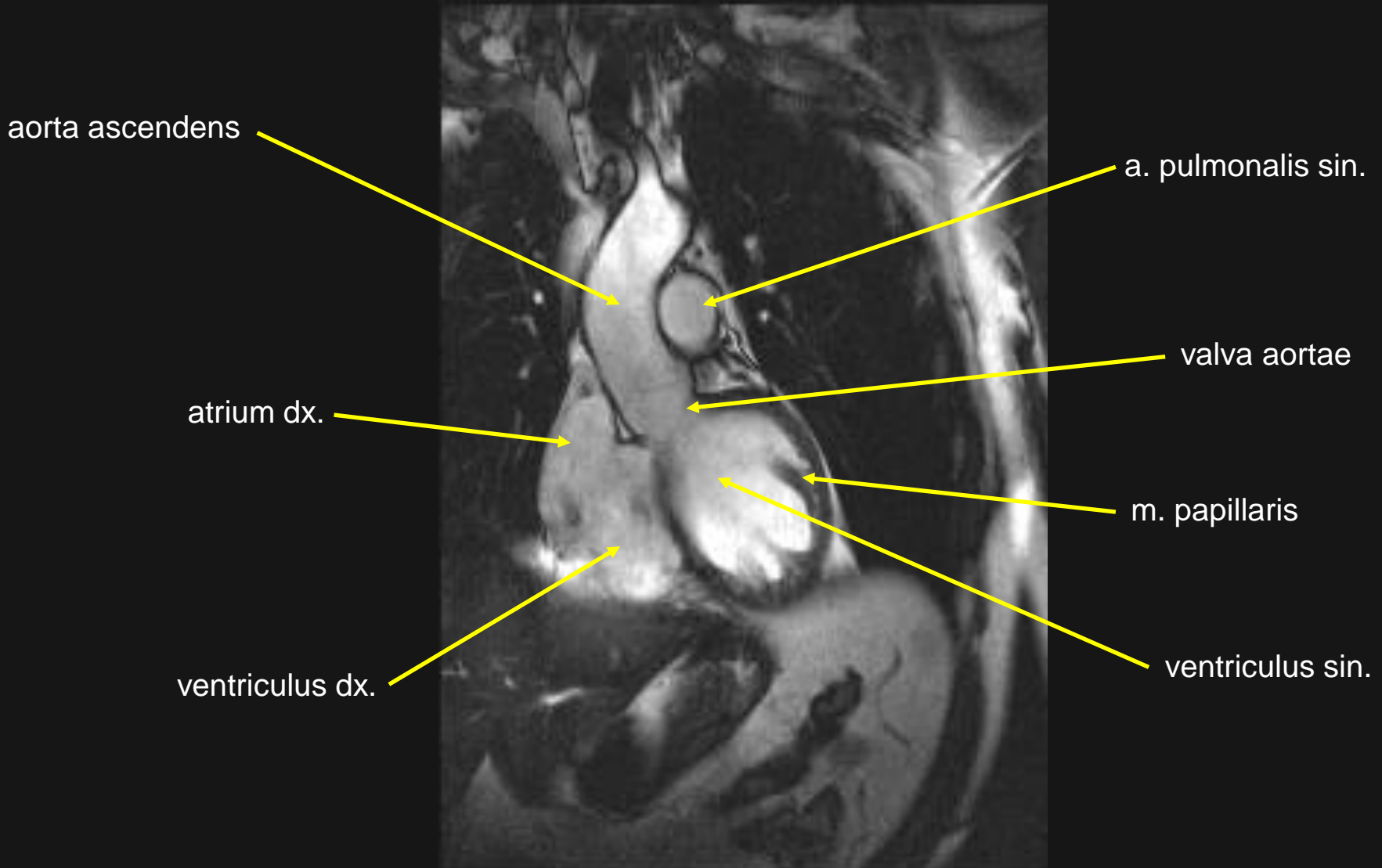

MR srdce: 2komorová projekce – dlouhá osa

MRI of the heart: 2-chamber vertical long axis



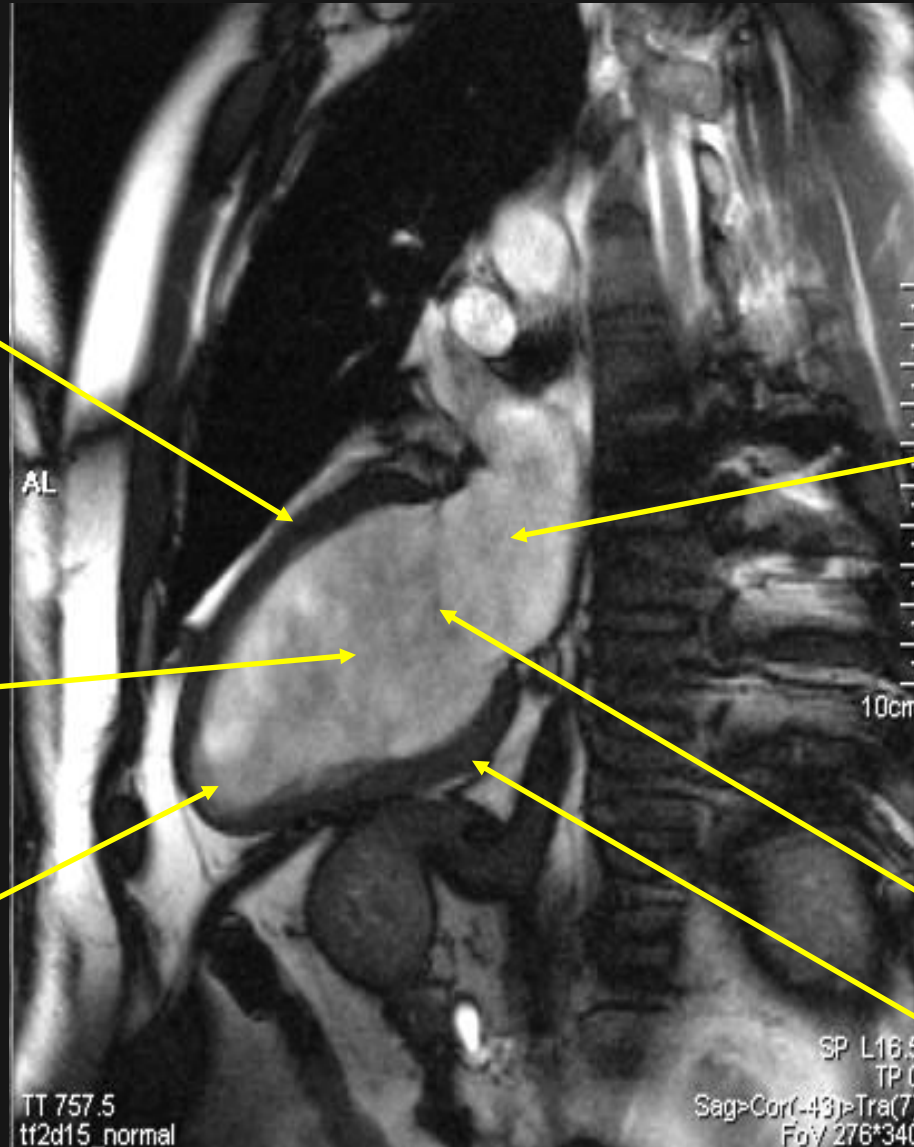

ventriculus sinister
(paries anterior)

atrium sin.

ventriculus sinister
(cavitas)

valva bicuspidalis/mitralis

apex cordis

ventriculus sinister
(paries posterior)

MR srdce: vtoková část pravé komory

MRI of the heart: pars/tractus inffluxionalis ventriculi dextri (right ventricular inflow tract)



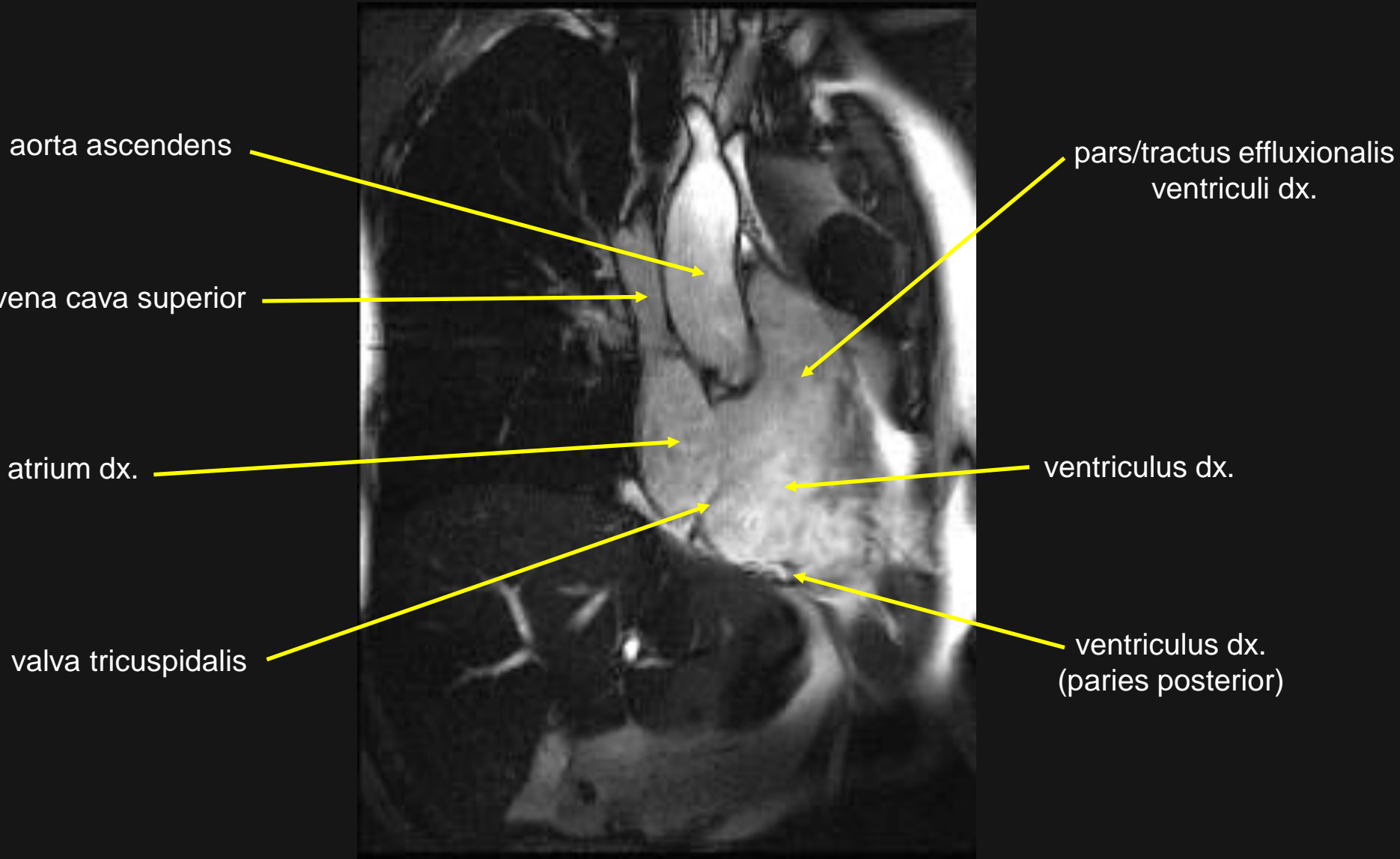

MR srdce: vtoková část pravé komory

MRI of the heart: pars/tractus inffluxionalis ventriculi dextri (right ventricular inflow tract)



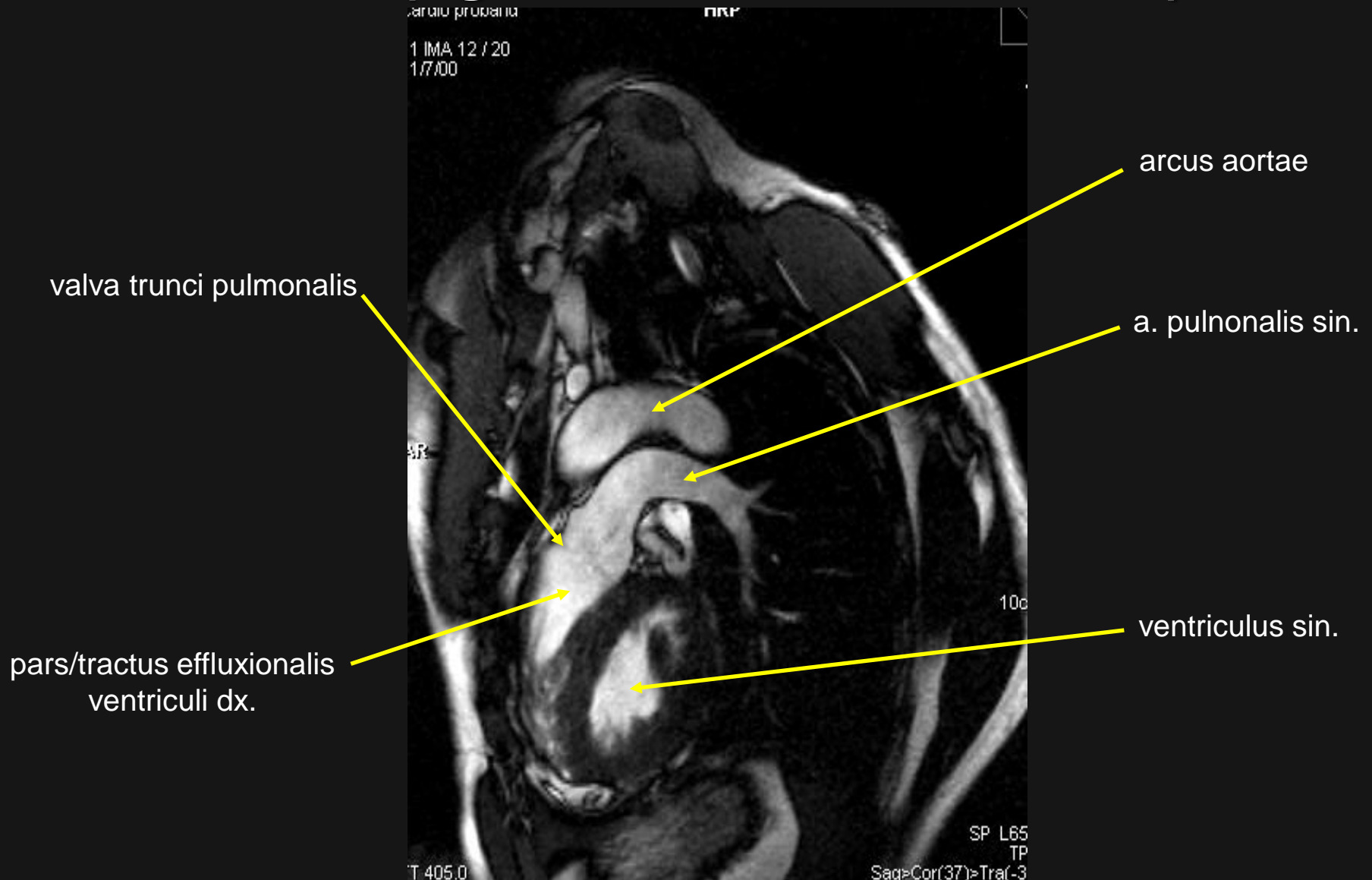

3D rekonstrukce CT angiografie tepen krku a hlavy

3D reconstruction of CT angiography of the head and neck arteries



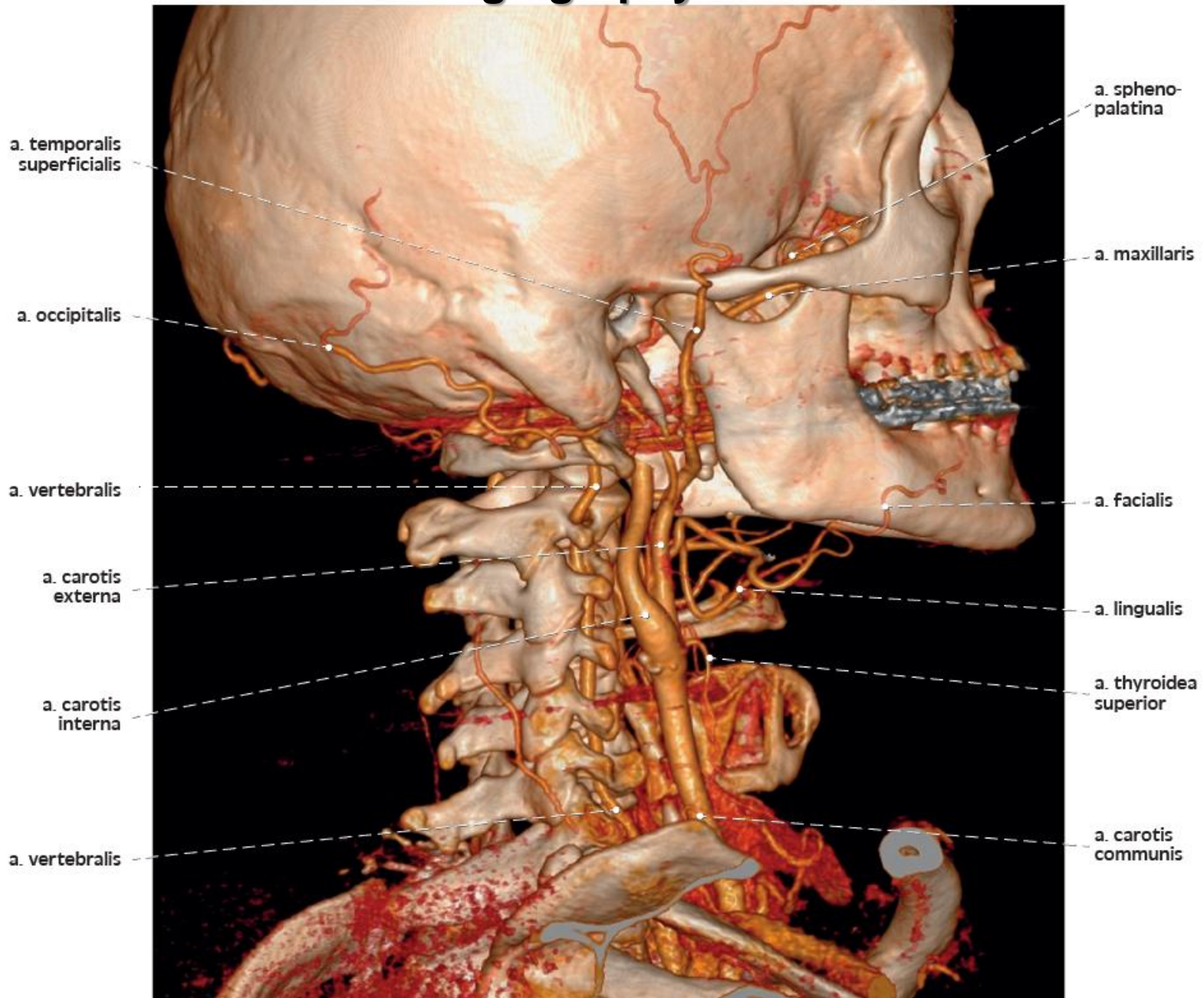

3D rekonstrukce CT angiografie plícnice

3D reconstruction of CT angiography of the truncus pulmonalis

aa. lobares superiores dx.

aa. lobares superiores sin.

a. pulmonalis sin.

truncus pulmonalis

a. lobares inferiores sin.

corpus sterni

a. pulmonalis dx.

a. lobaris media

a. lobares inferiores dx.



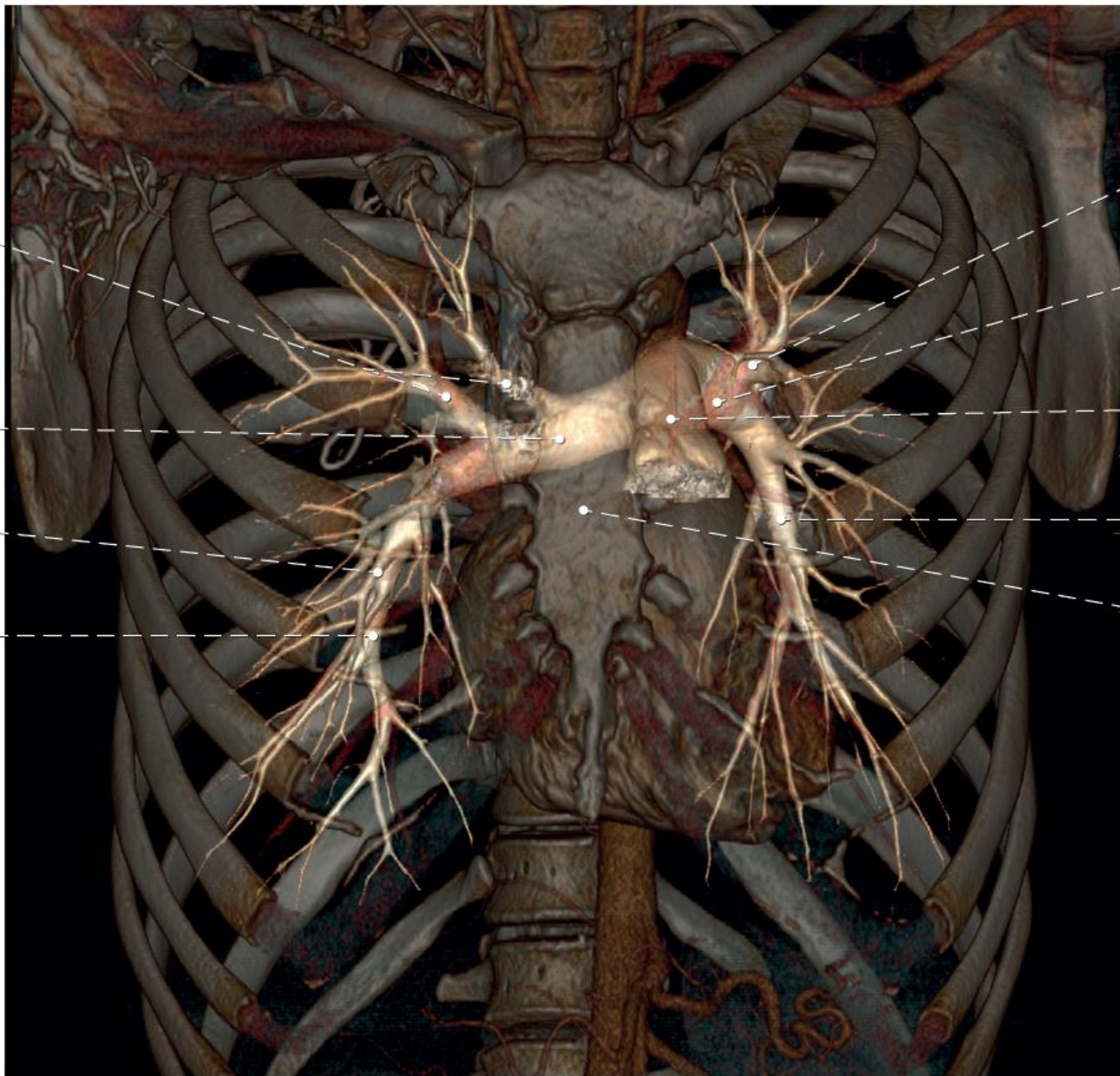

3D rekonstrukce CT angiografie srdečníce

3D reconstruction of CT angiography of the aorta



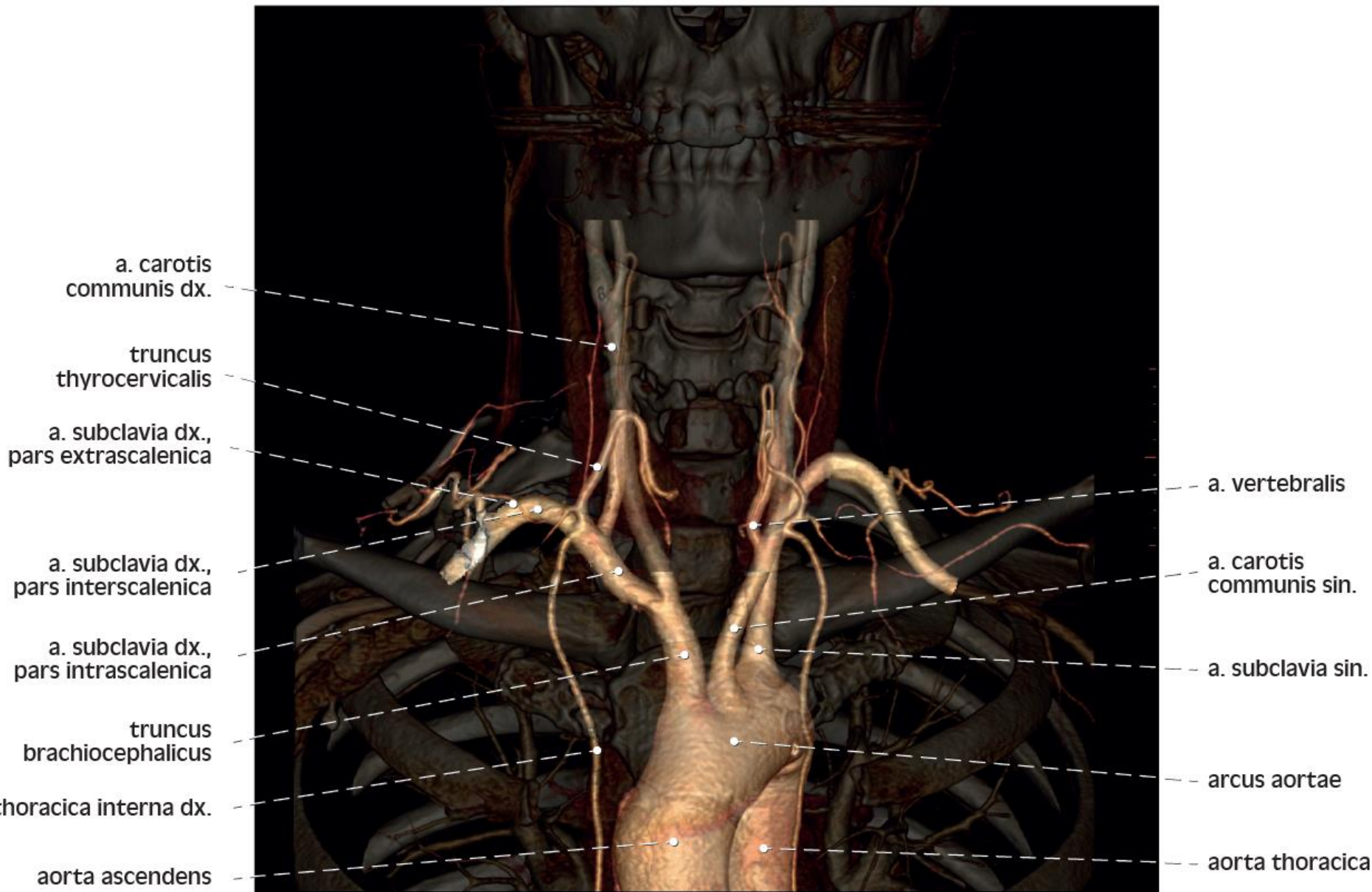

3D rekonstrukce CT angiografie srdečníce

3D reconstruction of CT angiography of the aorta



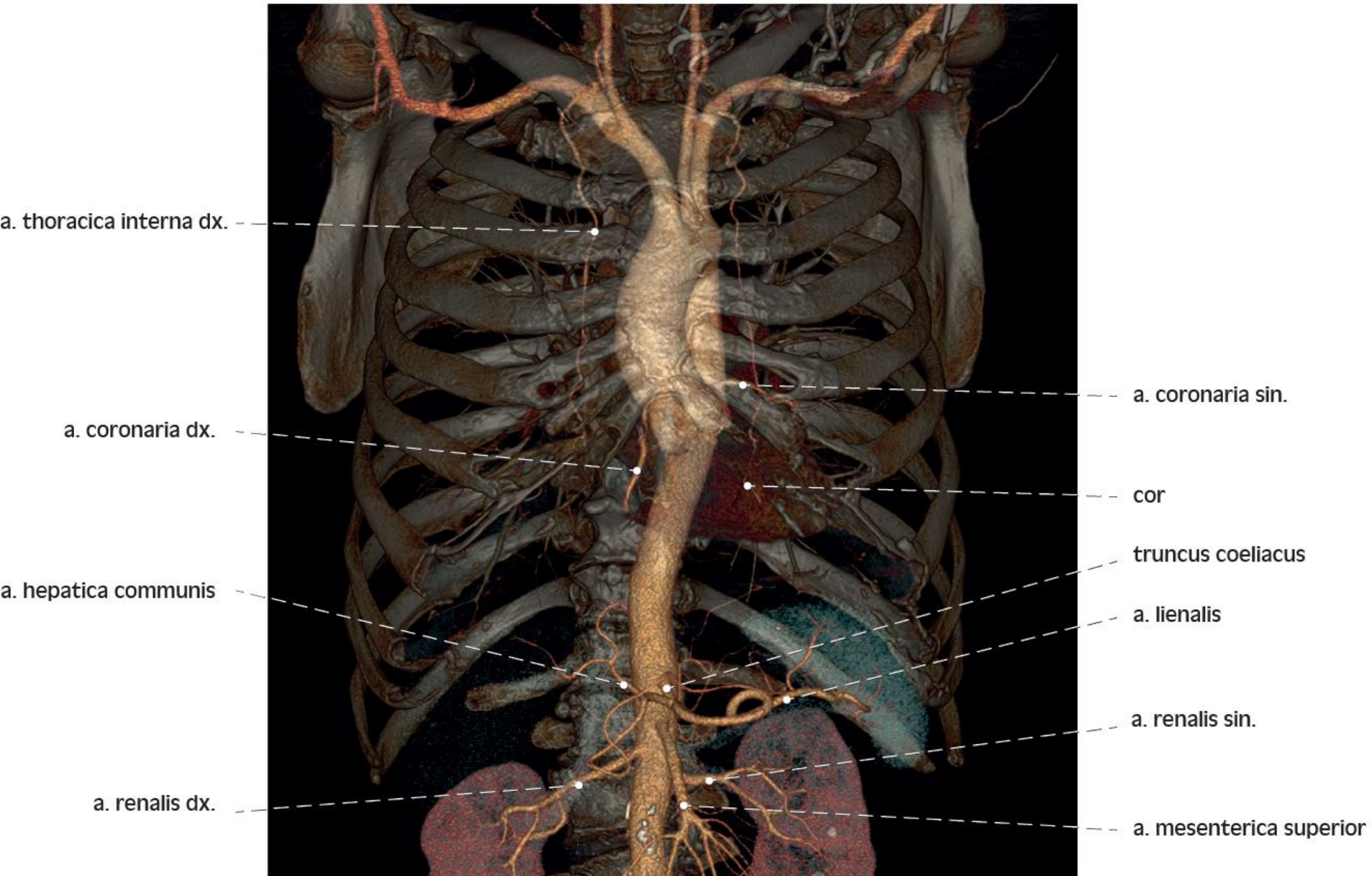

3D rekonstrukce CT angiografie srdečníce

3D reconstruction of CT angiography of the aorta



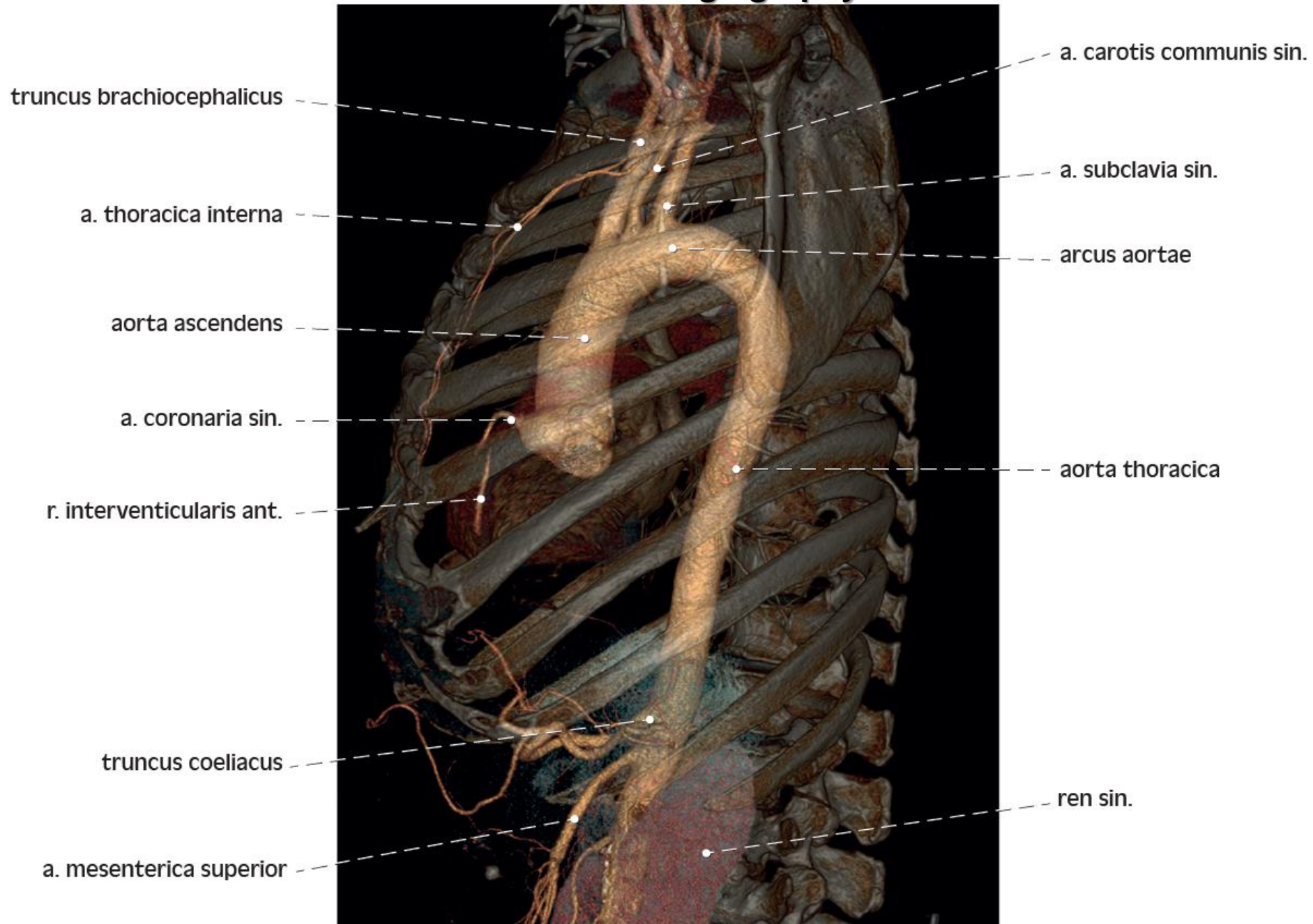

3D rekonstrukce CT angiografie břišní srdečnice

3D reconstruction of CT angiography of the aorta abdominalalis



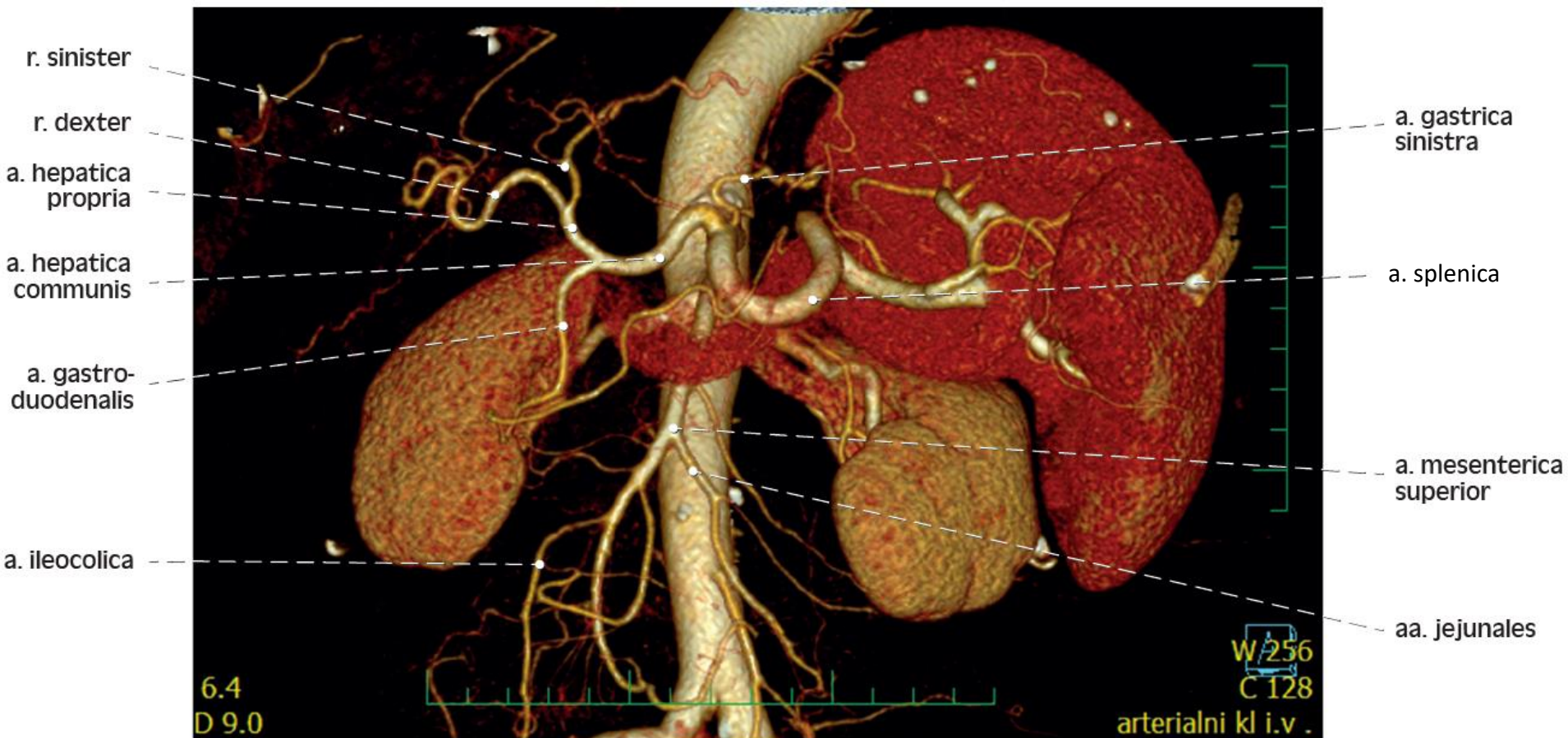

3D rekonstrukce CT angiografie břišní srdečnice

3D reconstruction of CT angiography of the aorta abdominalis



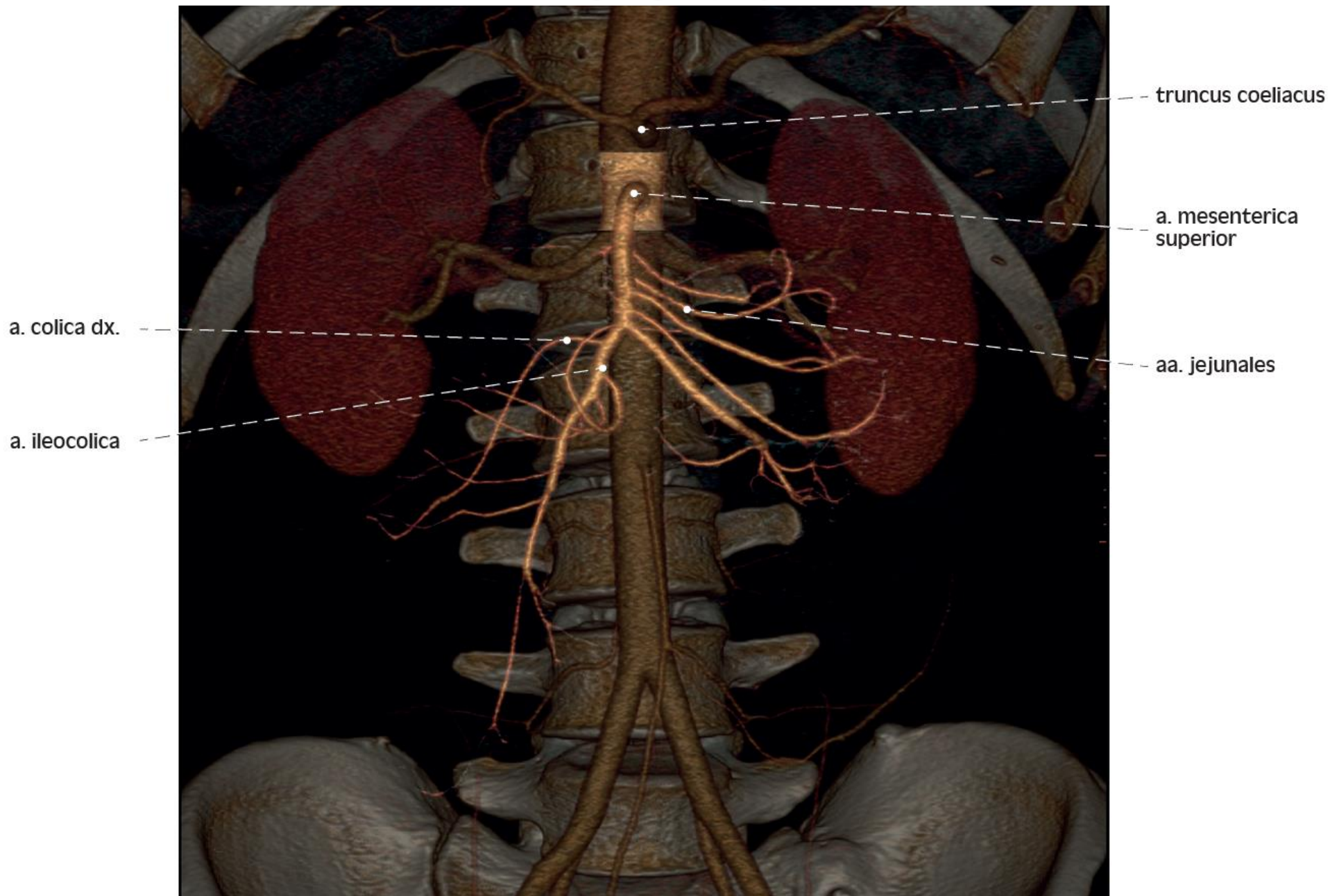

3D rekonstrukce CT angiografie břišní srdečnice

3D reconstruction of CT angiography of the aorta abdominalis

truncus coeliacus



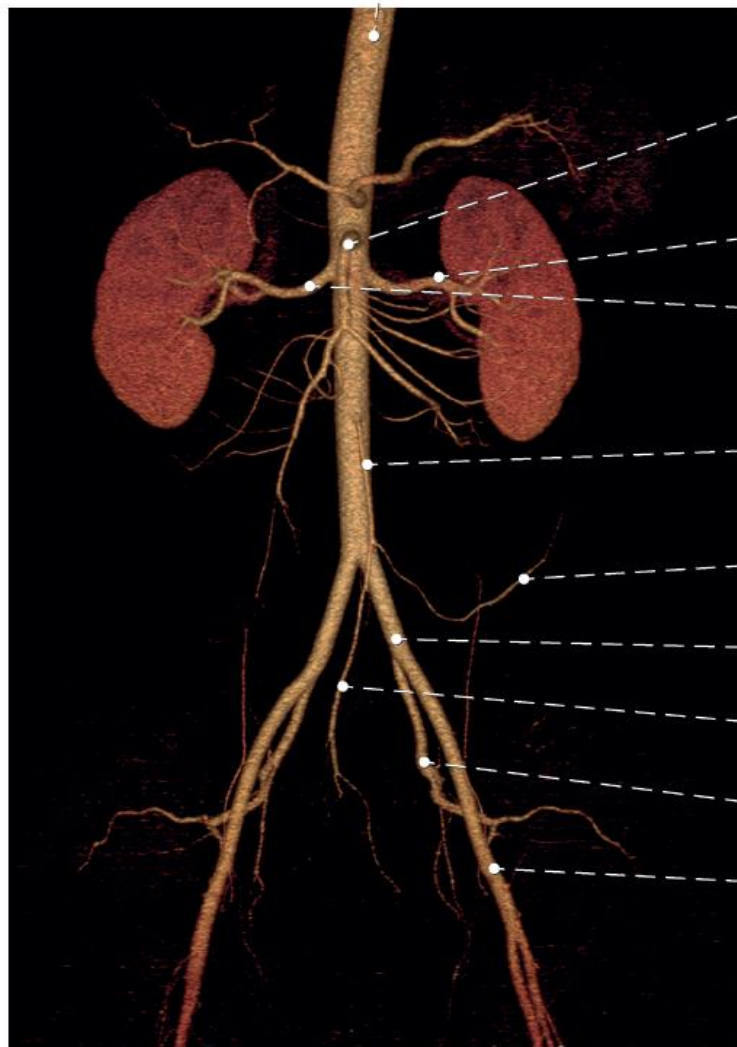

a. mesenterica superior

a. renalis sin.

a. renalis dx.

a. mesenterica inferior

a. colica sin.

a. iliaca communis

a. rectalis superior

a. iliaca interna

a. iliaca externa

a. splenica



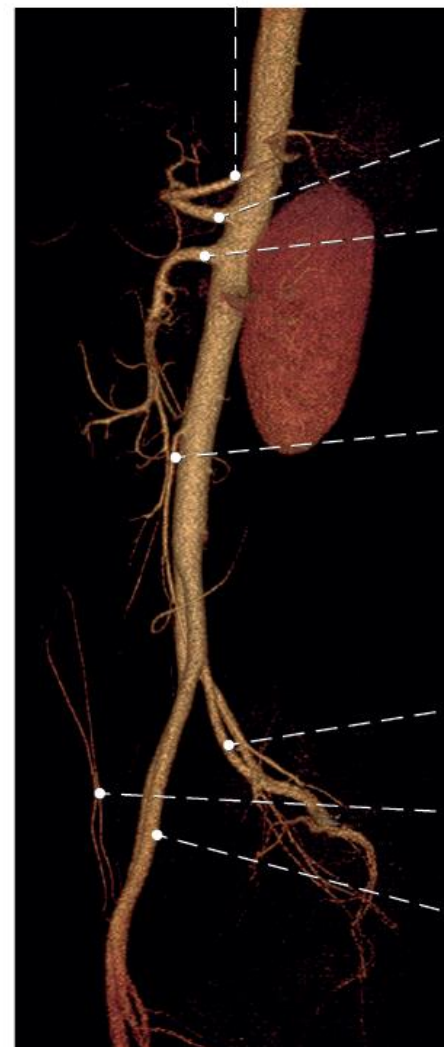

truncus coeliacus

a. mesenterica superior

a. mesenterica inferior

a. iliaca interna

a. epigastrica inferior

a. iliaca externa

3D rekonstrukce CT angiografie pánevních tepen

3D reconstruction of CT angiography of the arteriae iliacaе

