Respiratory system

Supplementary figures

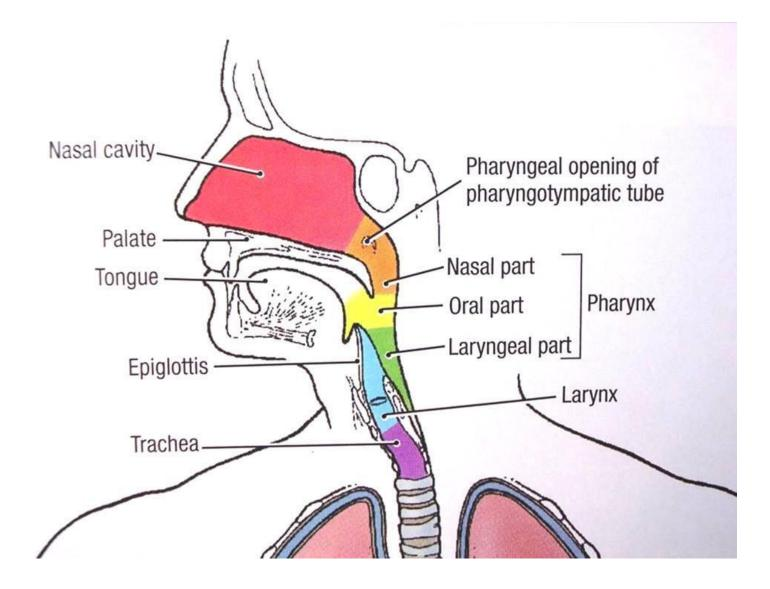

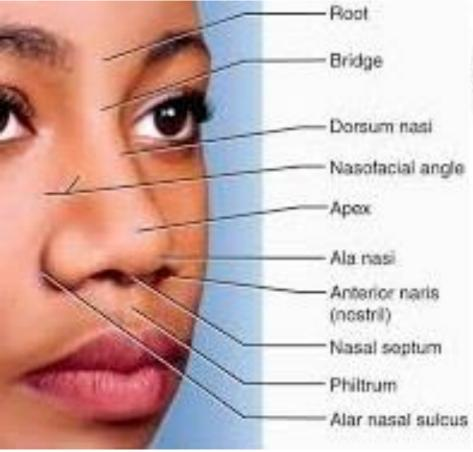

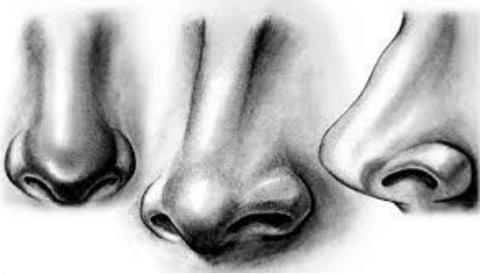

Anterolateral view

Frontal bone Nasal bones Frontal process of maxilla Lateral process of septal nasal cartilages Septal cartilage Minor alar cartilage Accessory nasal cartilage Lateral crus Major alar \$ cartilage Medial crus Nasal septal cartilage tissue Anterior nasal spine of maxilla Alar fibrofatty tissue Infraorbital foramen

Inferior view Major alar cartilage Lateral Medial crus crus Anterior nasal Alar fibrofatty spine of maxilla Nasal septal Intermaxillary cartilage suture

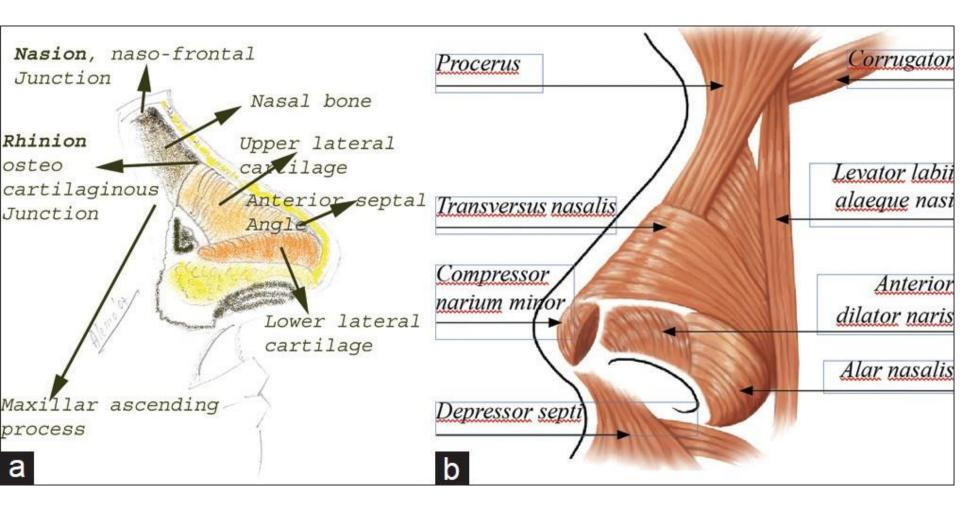

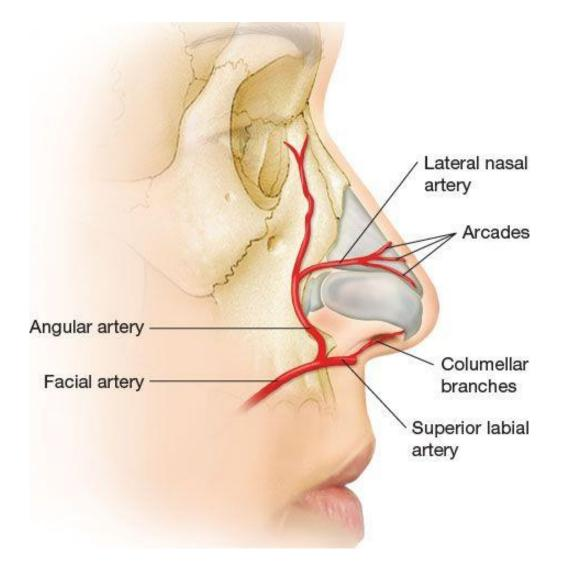

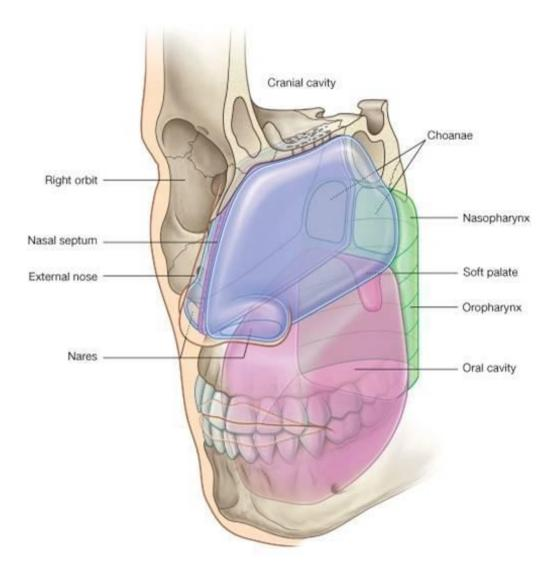

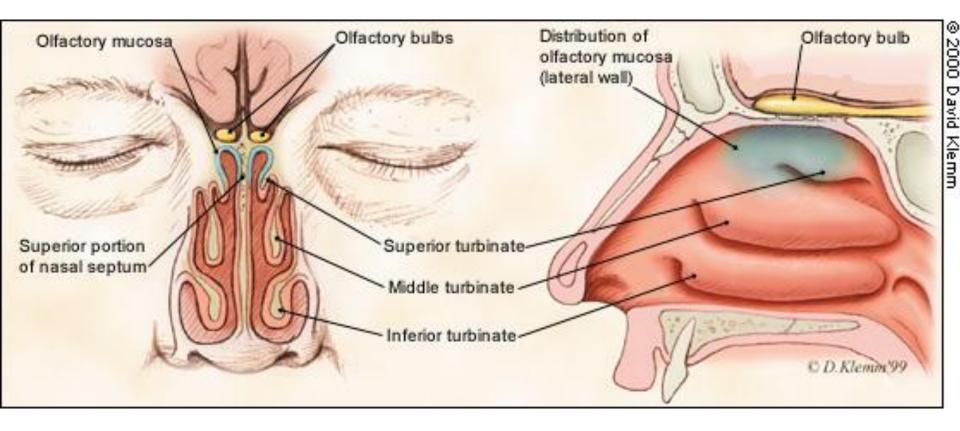

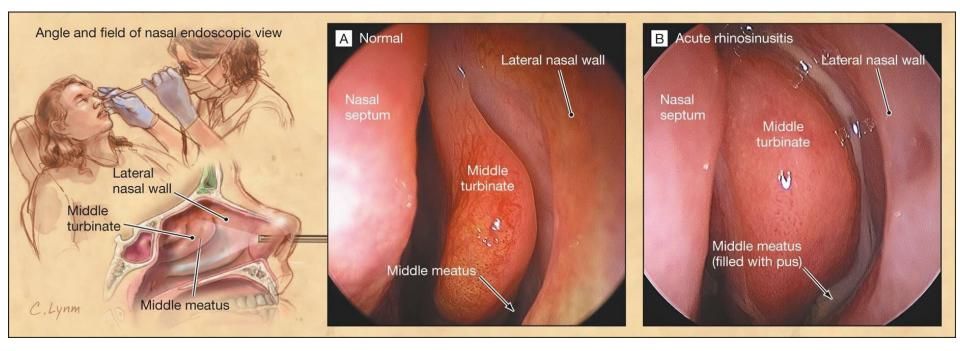

Rhinoscopy

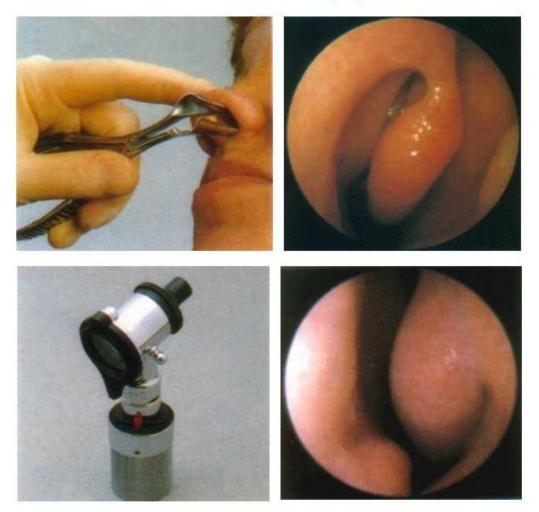

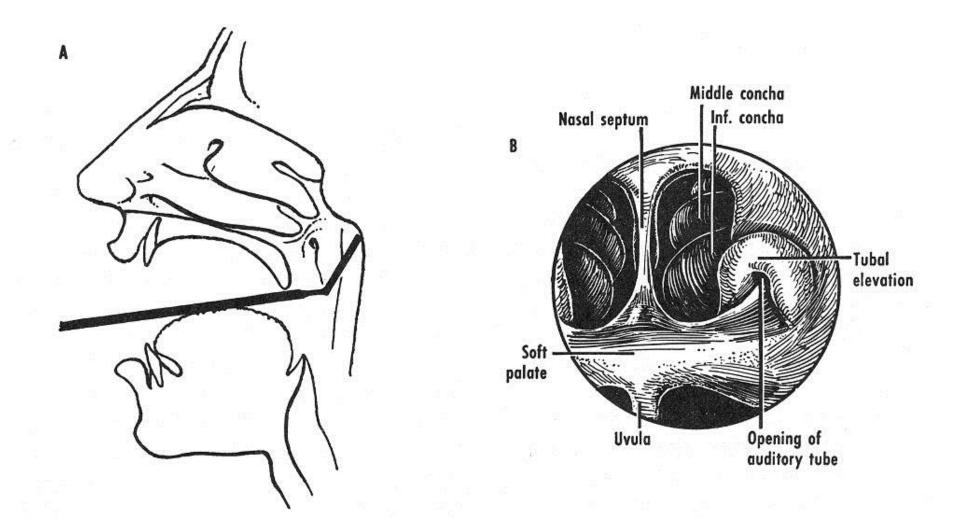

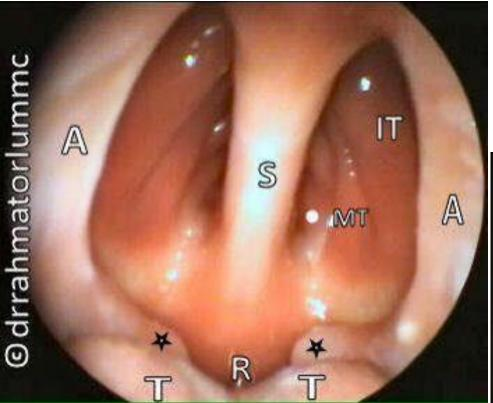

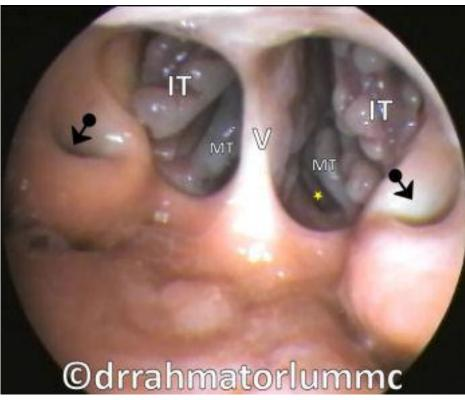

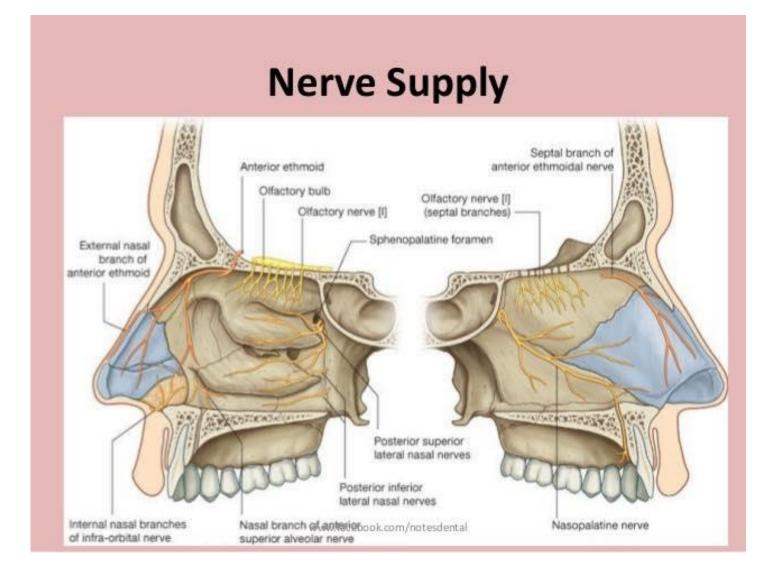

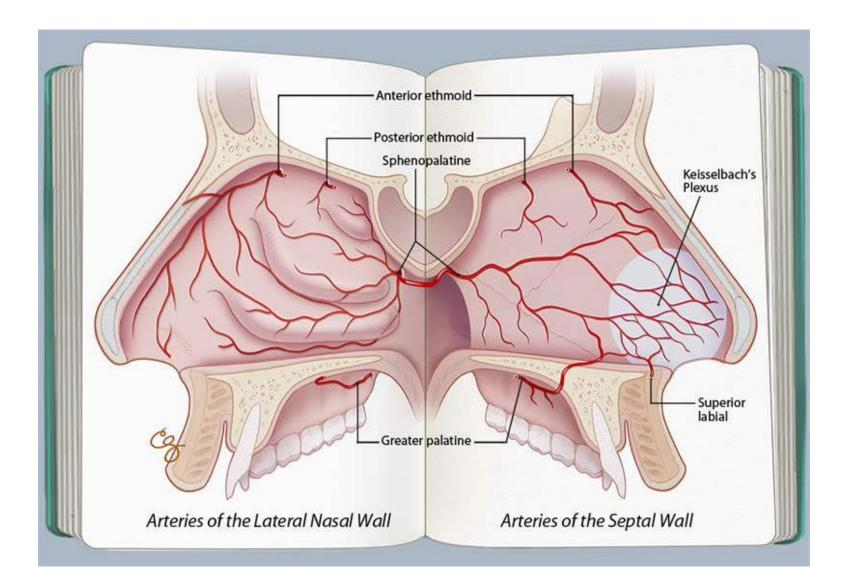

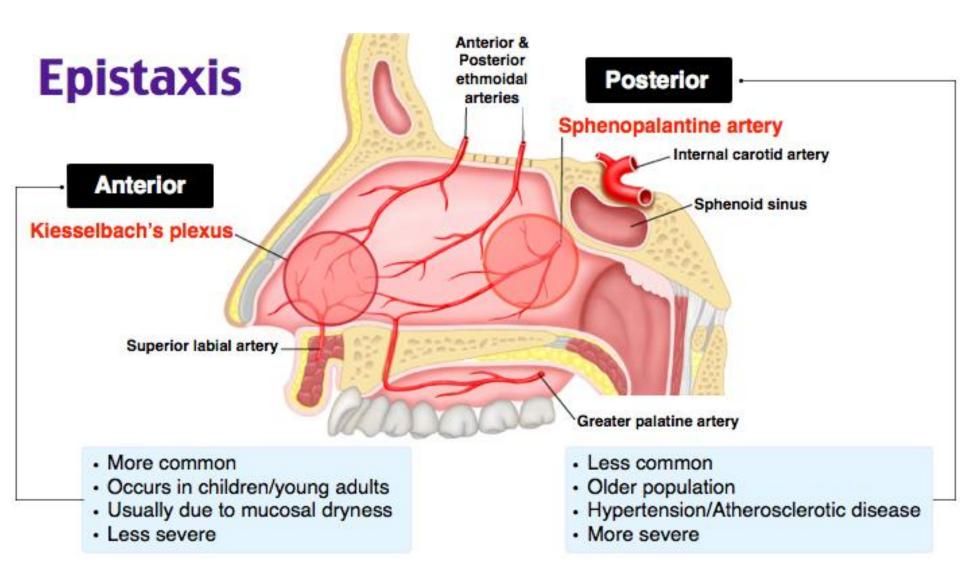

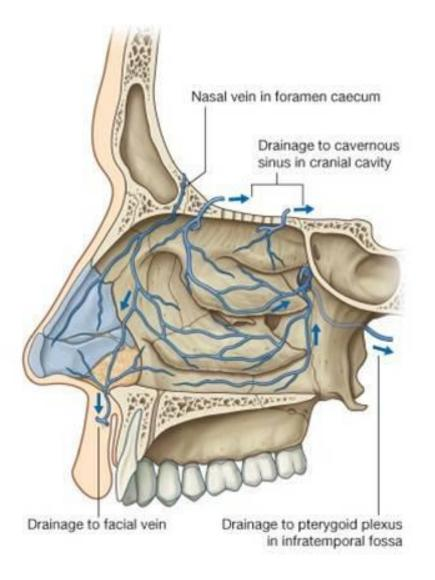

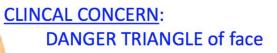

CNS

Infections can be carried to CNS via valve-less veins of face

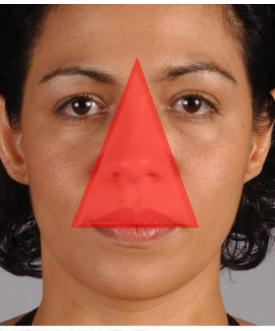

Copyright @ 2014 Wolters Kluwer Health | Lippincott Williams & Wilkins

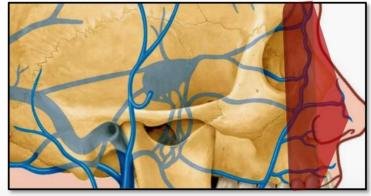

Lymph Drainage of the Nasal Cavity

Lymph vessels draining the vestibule, end in submandibular nodes. The rest of nasal cavity is drained to upper deep cervical nodes.

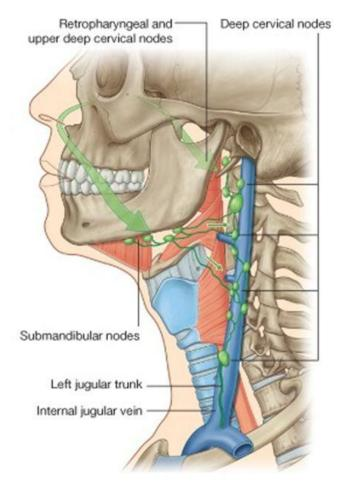

Pharynx

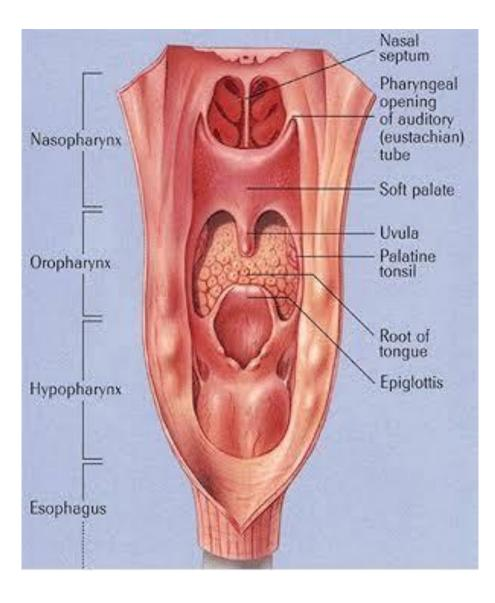

Anatomy of the Larynx

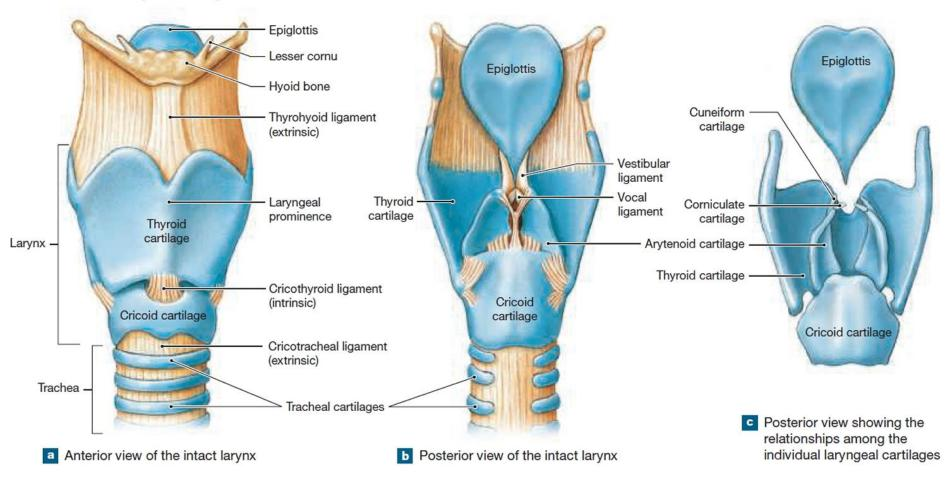

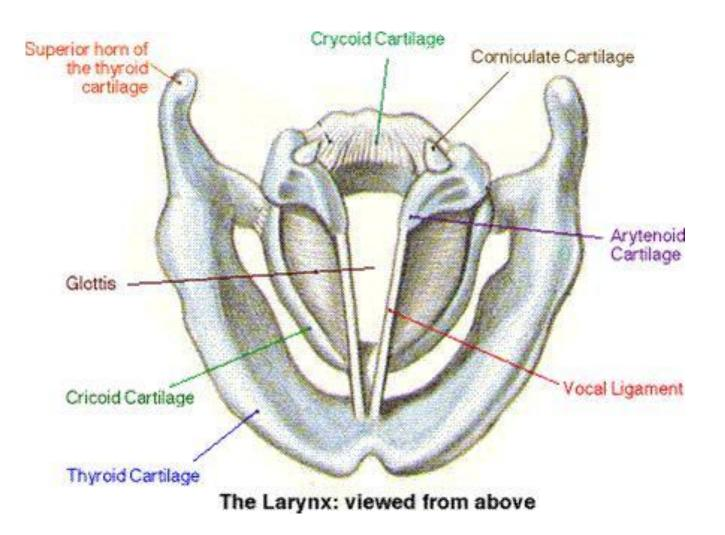

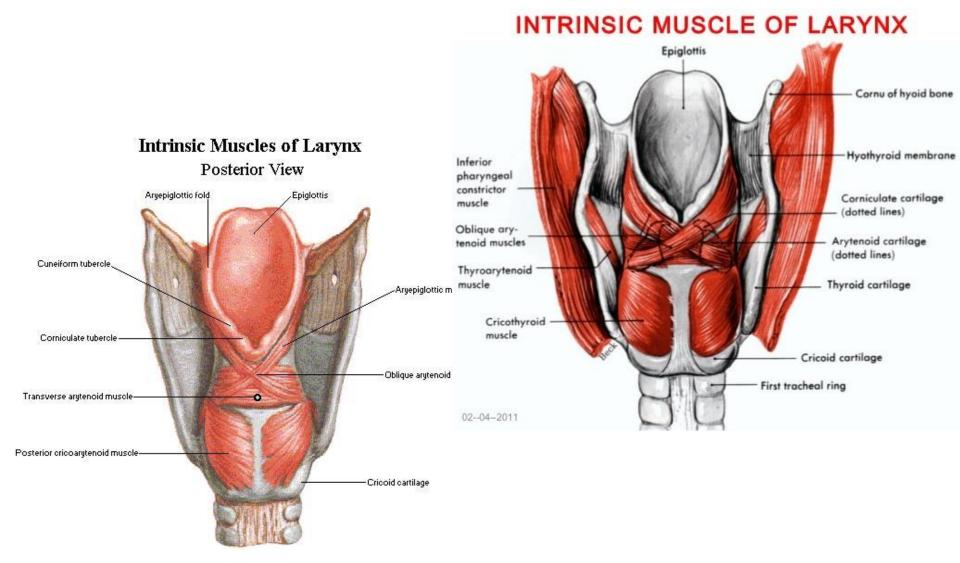

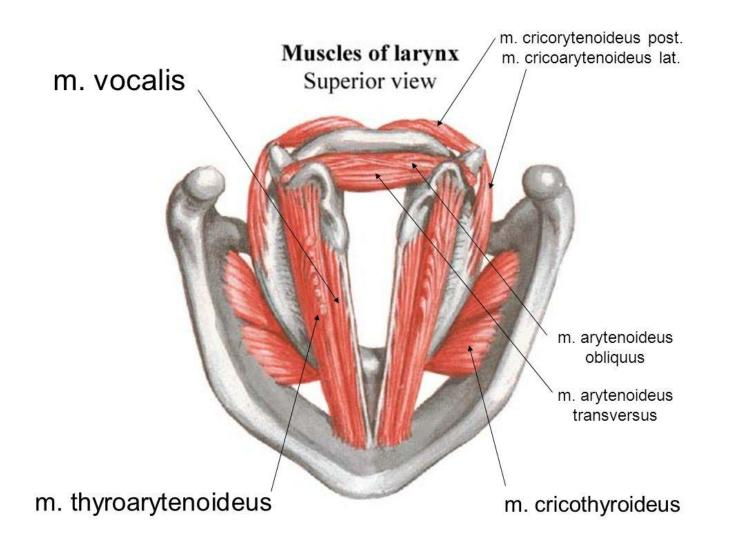

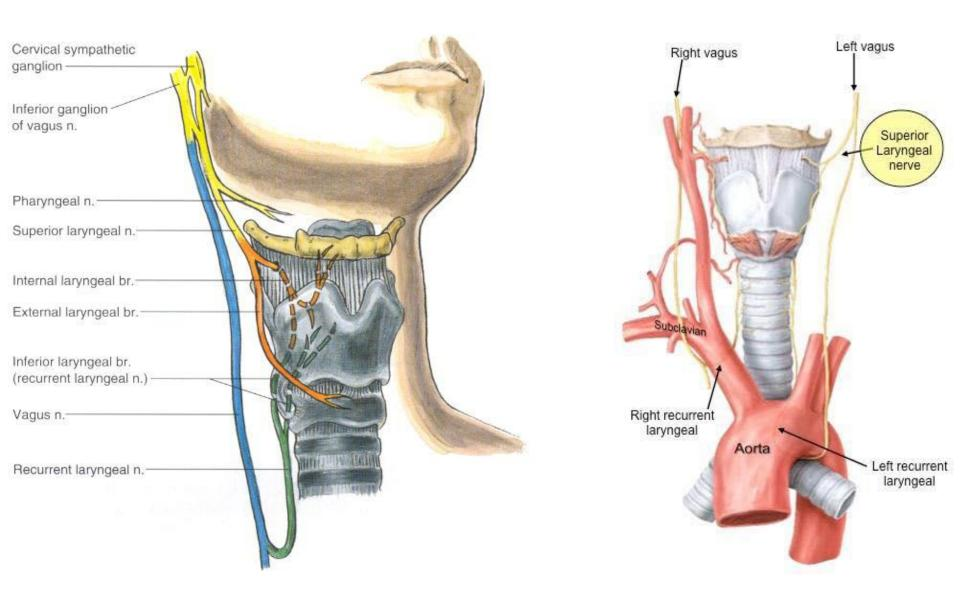

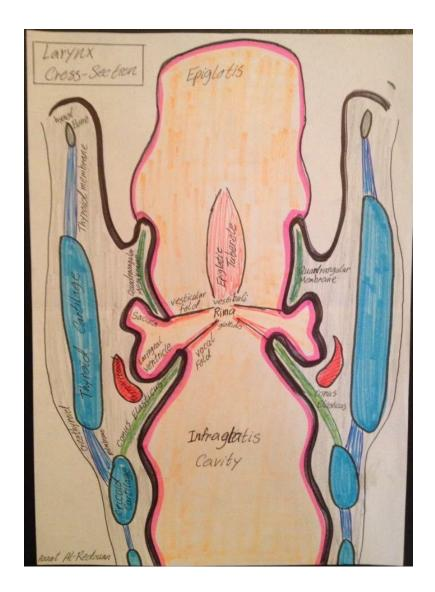

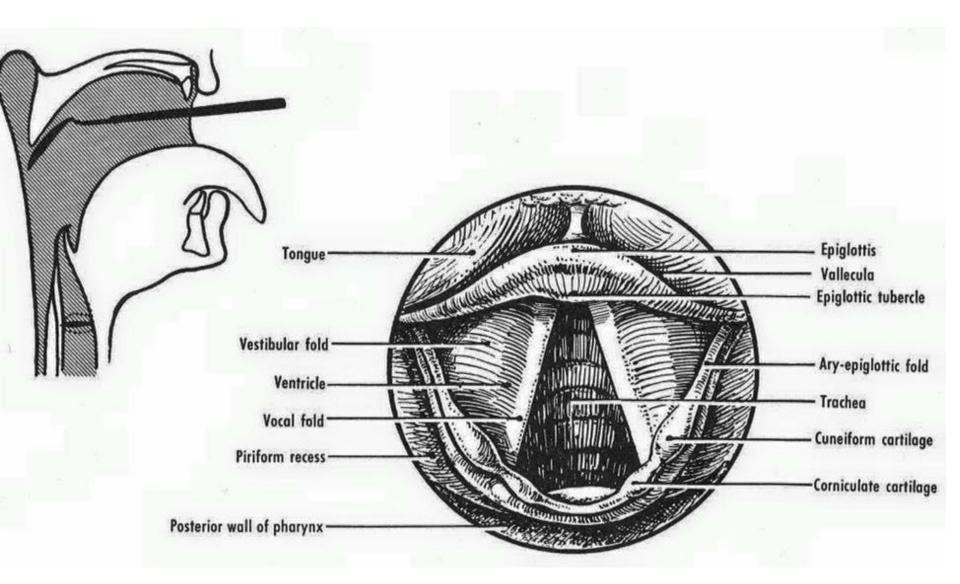

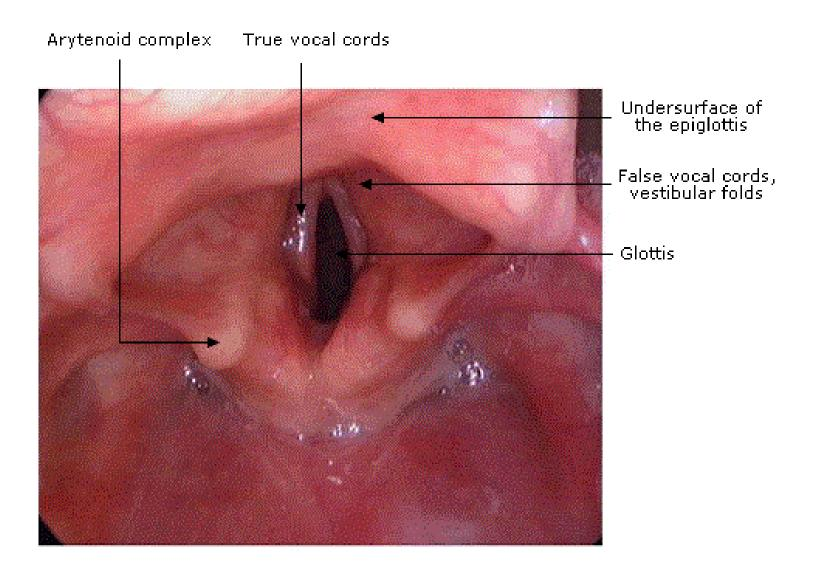

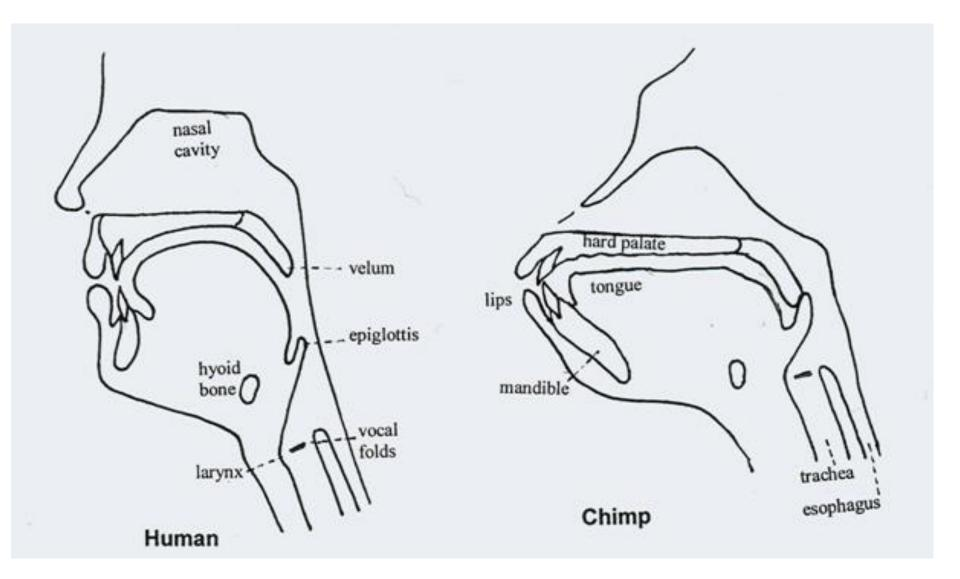

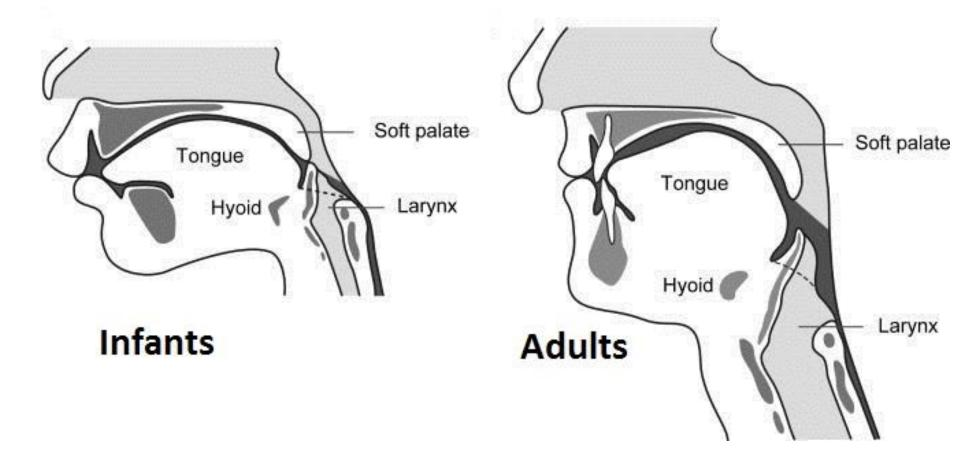

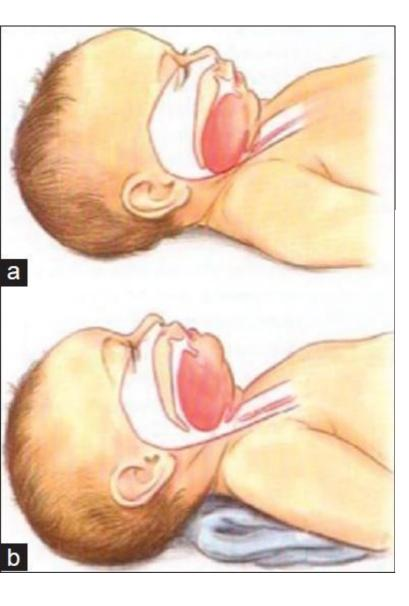

First aid: Opening the airways- Infants Vs **ADULTS** Tonque Tongue Blocked Airway Open Airway

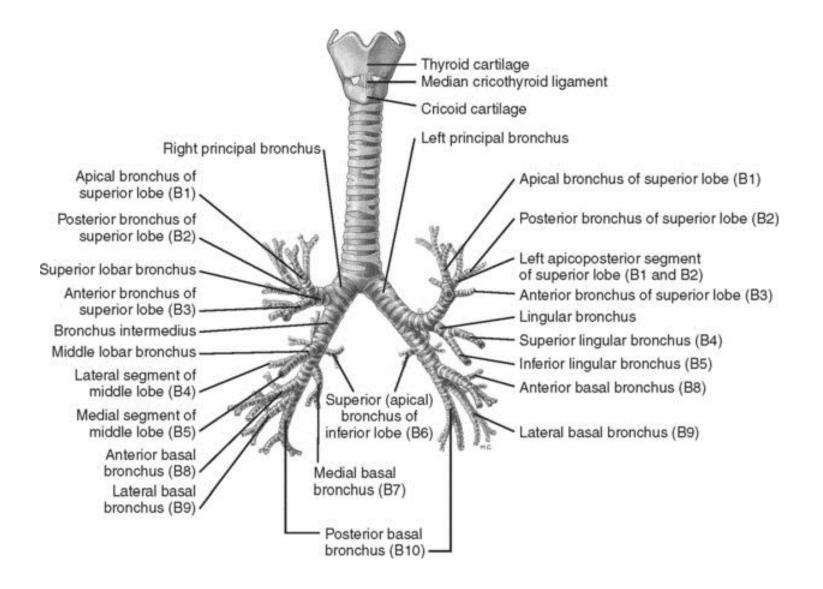

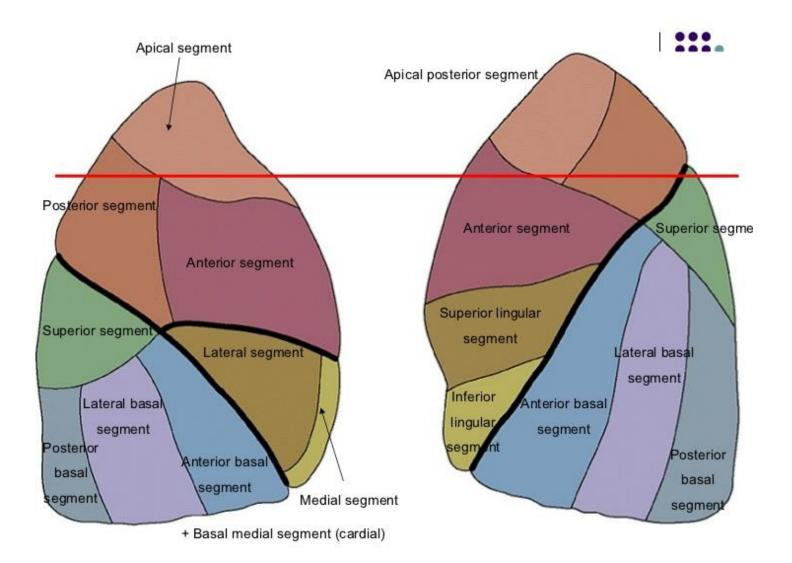

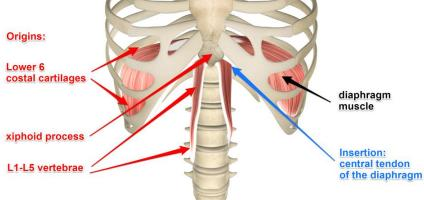

Medial Arcuate Ligament: arc over psoas major (bilateral); sympathetic chains pass posterior to this ligament

Lateral Arcuate Ligament: arc over quadratus lumborum (bilateral)

R and L Diaphragmatic Crus: both crura form aortic hiatus and median arcuate lig.; right crus forms esophageal hiatus

Esophageal

WS

Median Arcuate

aorta (unpaired)

Ligament: arc over





















