Female Genital System



Department of Anatomy

Second Faculty of Medicine Charles University

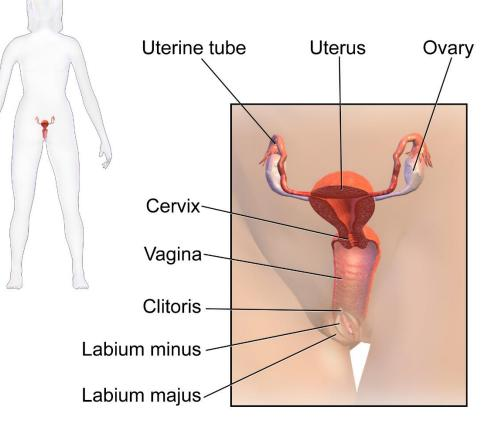

MUDr. Azzat Al-Redouan

The Female Reproductive System

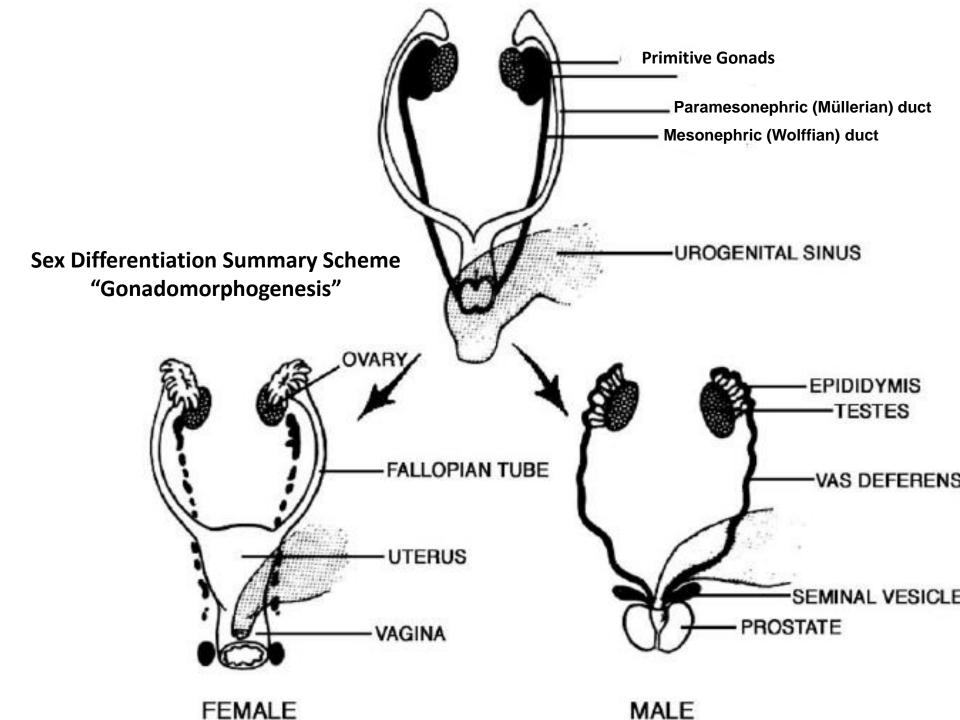

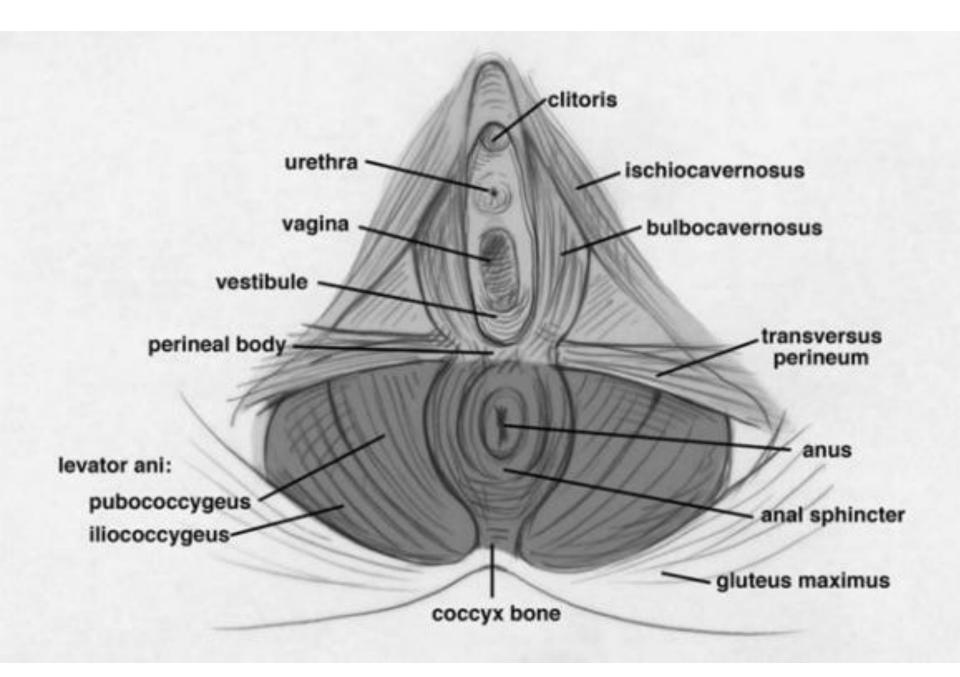

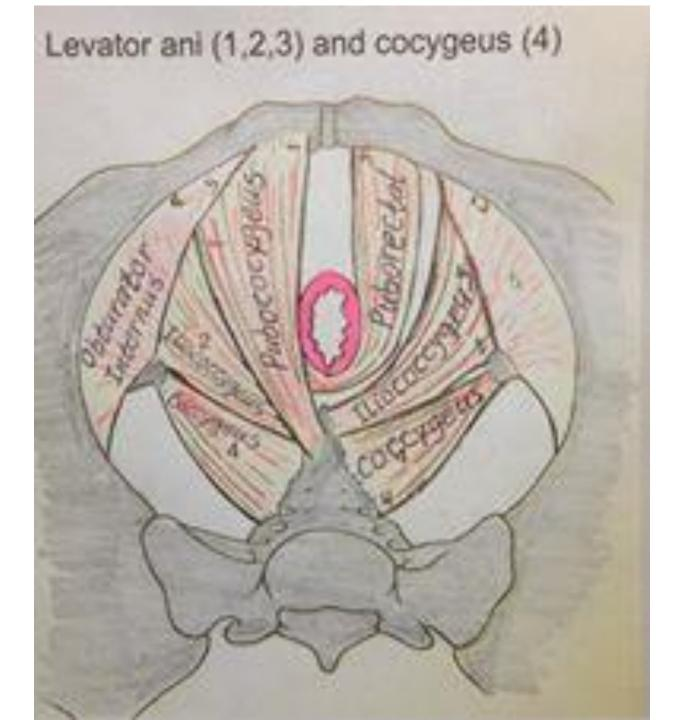

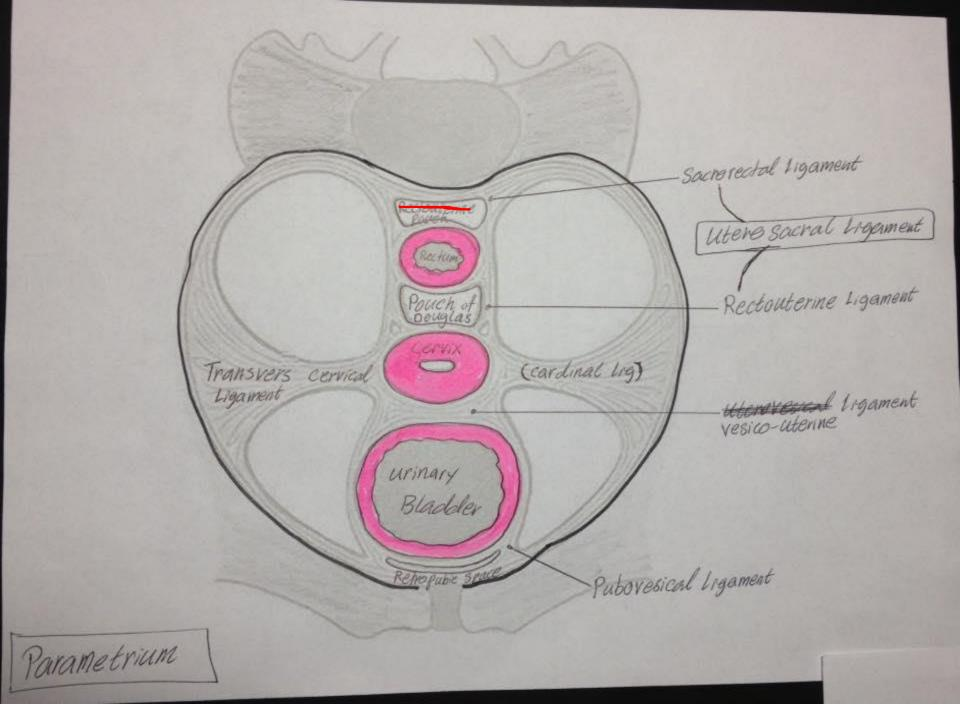

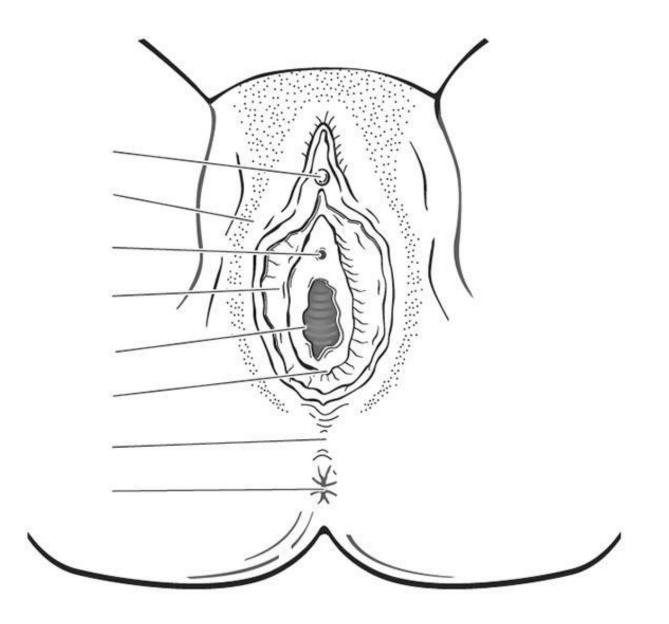

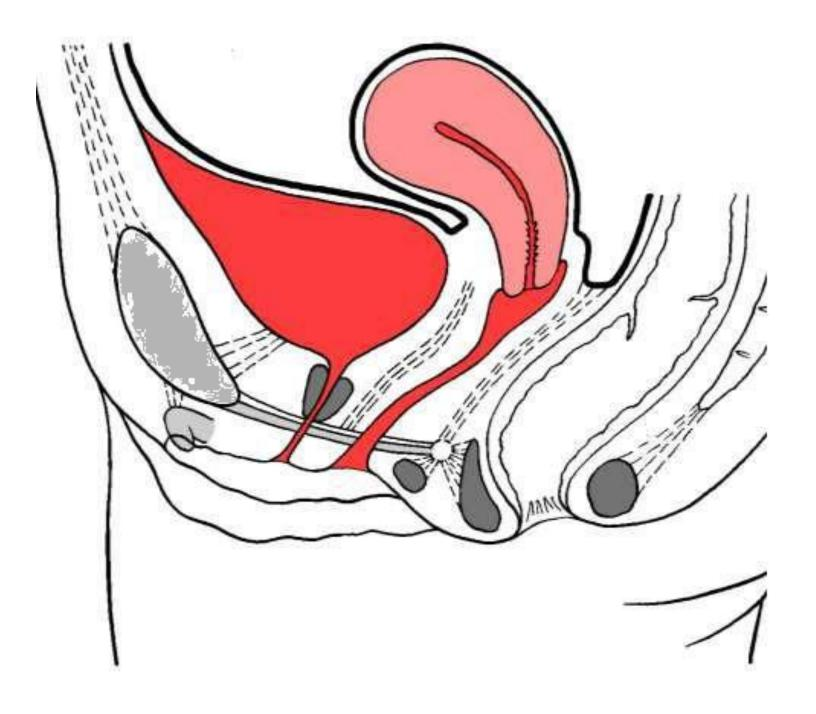

Displaced Positions of the Uterus:

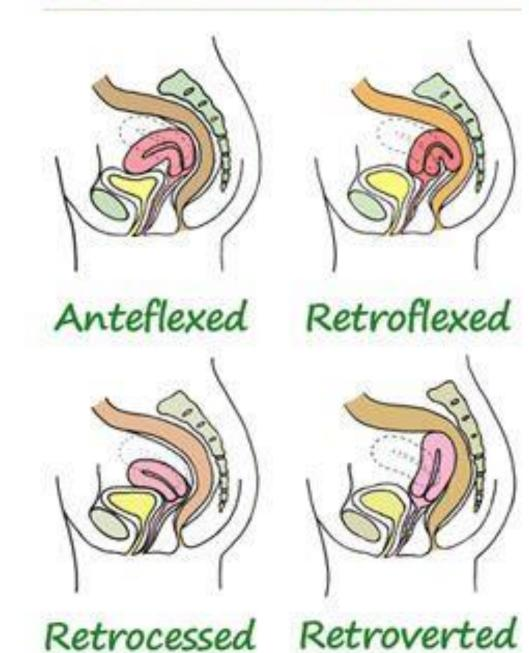

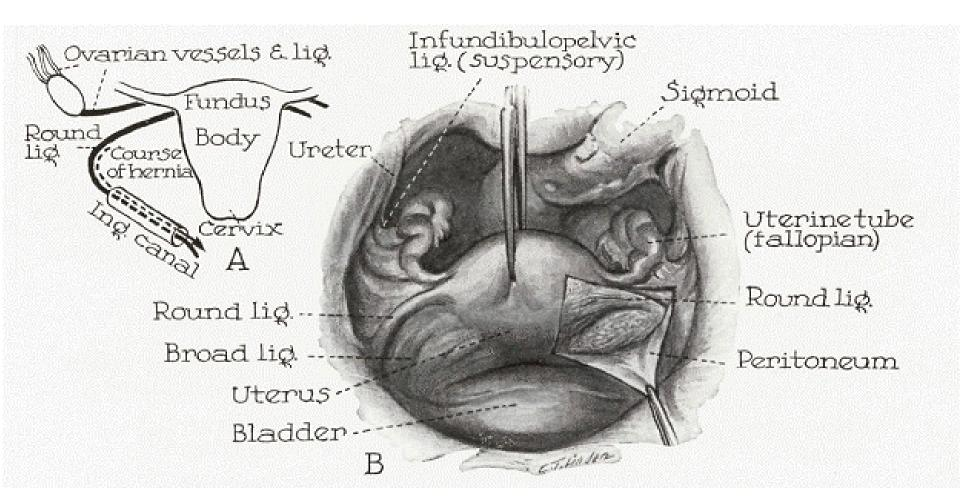

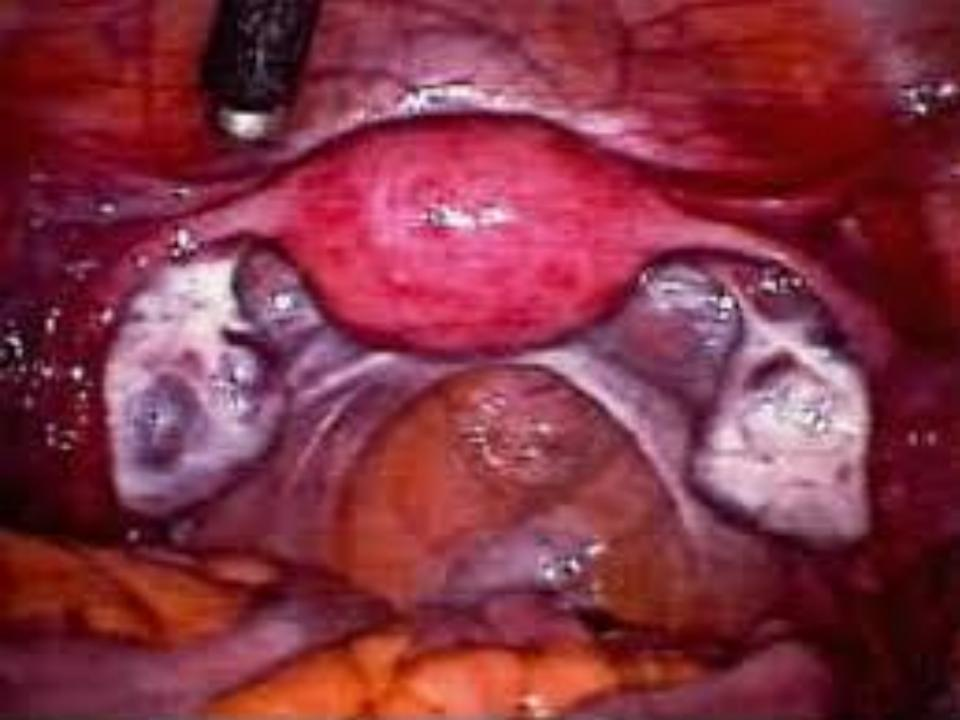

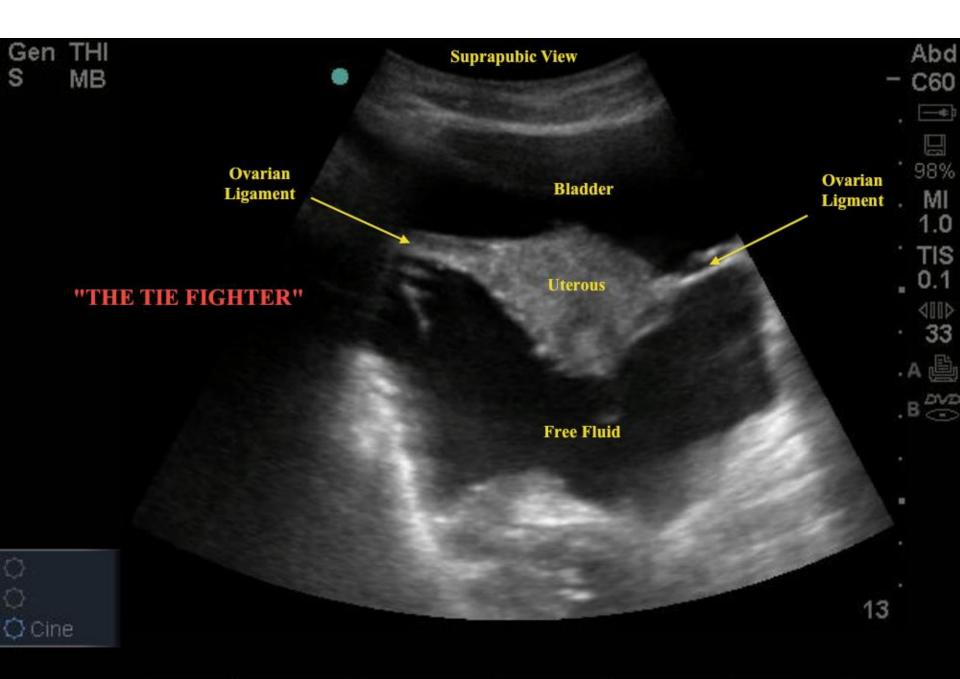

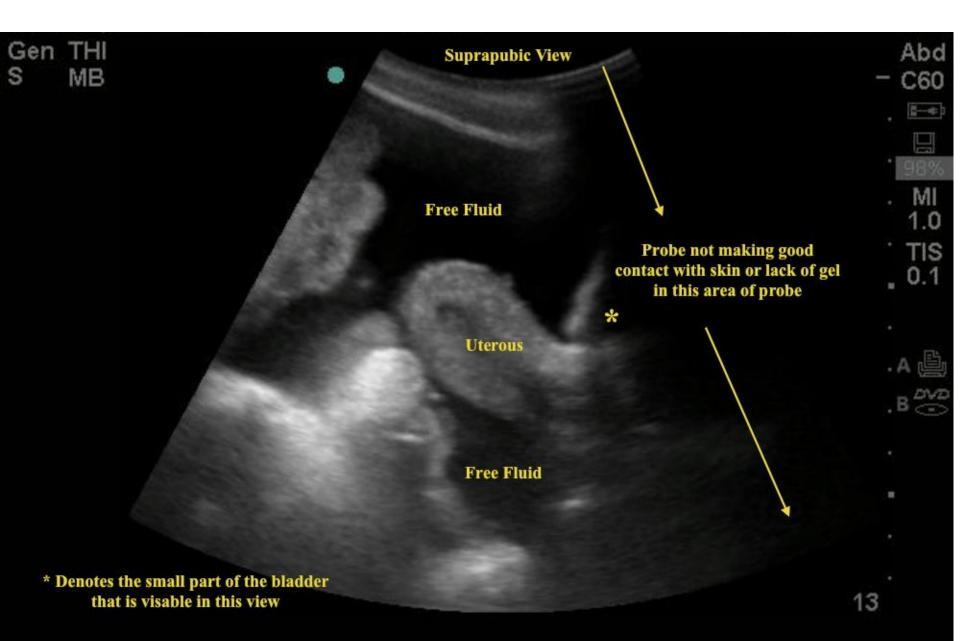

COMMON ILIAC ARTERY AND ITS BRANCHES (FEMALE)

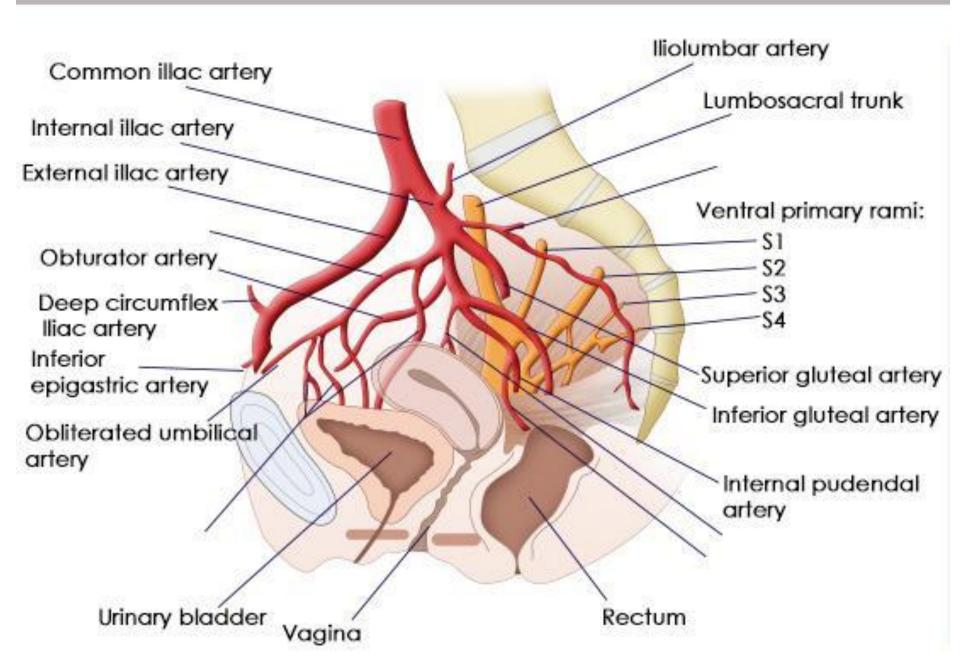

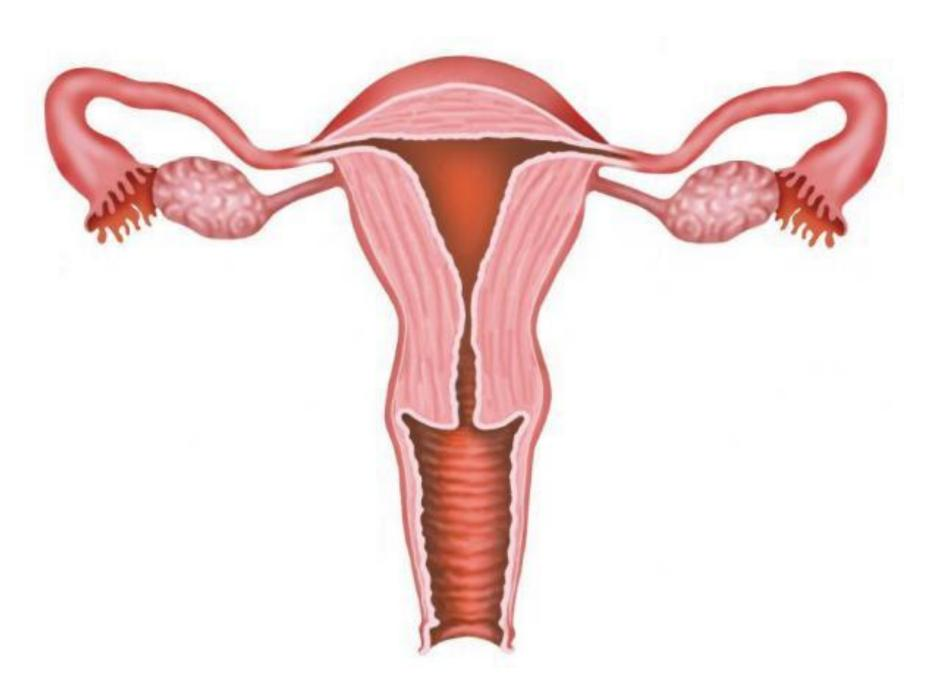

Sample Use Only - Copy

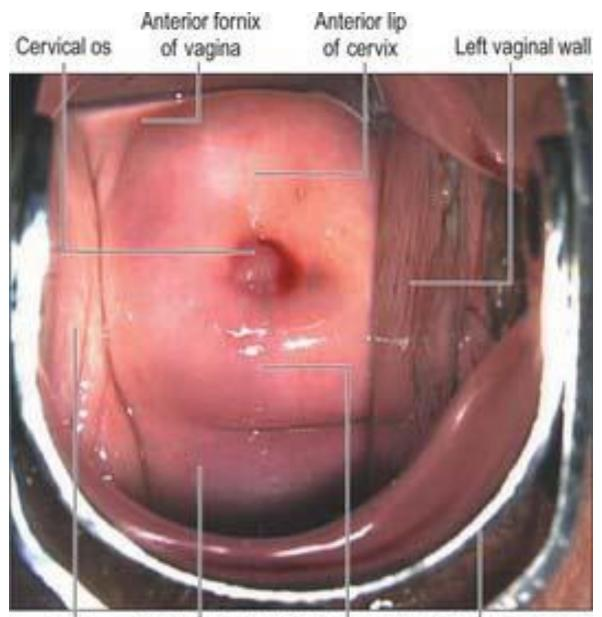

Right Posterior fornix Posterior lip of Cuscoe's speculum vaginal wall of vagina cervix

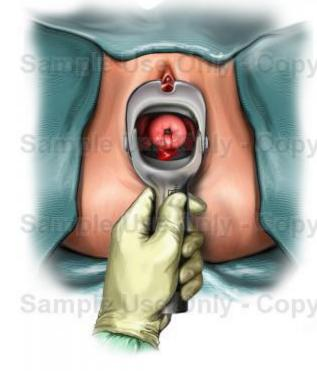

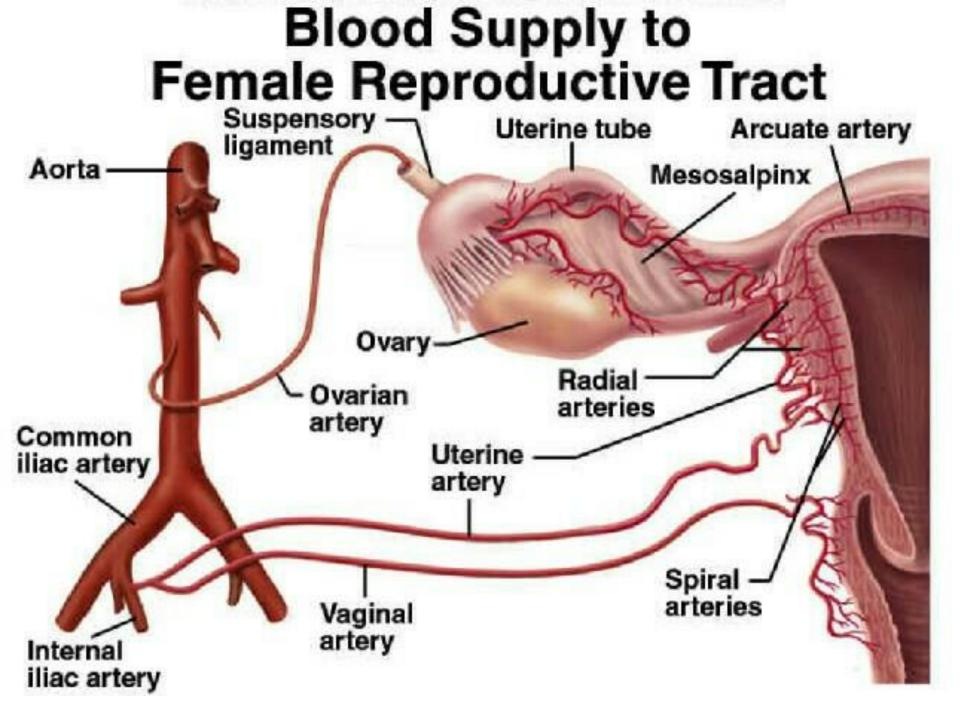

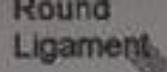

Suspenson ligament Ovarian Ligament Litenus

Cardinal Ligament

Utero Sacral Ligament

Suspenso

Ligament

Cardinal Ligament

Utero Sanral Ligame



















